

Idiopathic hypereosinophilic syndrome with cutaneous necrosis and multiorgan embolism



Huan Wang, MD,^a Hua Zhong, MD,^b WenChieh Chen, MD,^c Haixing Cheng, BA,^a
Fei Hao, MD, PhD,^d and Zhiqiang Song, MD, PhD^a
Chongqing, China and Munich, Germany

Key words: cutaneous necrosis; embolism; hypereosinophilic syndrome.

INTRODUCTION

Hypereosinophilic syndrome (HES) is characterized by an absolute eosinophil count of $1.5 \times 10^9/L$ or greater for at least 6 months or on 2 examinations (interval ≥ 1 month). HES can cause multiple-organ dysfunction, including the skin (37%), lung (25%), gastrointestinal tract (14%), heart (5%), and nervous system (3%),¹ but multiple organ thromboses with cutaneous necrosis are rare. We report an idiopathic hypereosinophilic syndrome (HES_i) with cutaneous necrosis, deep venous thrombosis of the lower extremities, pulmonary embolism (PE), and liver infarction successfully treated with pulmonary thrombolysis, left lower extremity venous mesh implantation, anticoagulation, and glucocorticosteroids (GCS).

CASE REPORT

In May 2013, a 41-year-old man was admitted to our department with a 20- × 18-cm cutaneous necrosis on his left thigh (Fig 1, A). It began as a 4- × 5-cm nodule without redness, itch, or pain in April and rapidly progressed to necrosis in the following 2 weeks. Laboratory examinations found leukocytosis ($12.77 \times 10^9/L$) and hypereosinophilia (8.8%). There was no history of medication, trauma, or fever or family history suggestive of inherited thrombophilia.

Abbreviations used:

CT: computed tomography
GCS: glucocorticosteroids
HES: hypereosinophilic syndrome
HES_i: idiopathic hypereosinophilic syndrome
PE: pulmonary embolism

On admission, he had slight right chest pain, cough with bloody sputum and no fever or short of breath. Laboratory examinations found leukocytosis ($36.59 \times 10^9/L$) with hypereosinophilia (21.15×10^9), thrombocytopenia ($19 \times 10^9/L$), elevated liver enzymes (alanine aminotransferase, 178 IU/L; aspartate aminotransferase, 68 IU/L; gamma-glutamyl transferase, 329 IU/L), and slightly increased procalcitonin (0.51 ng/mL). The coagulative function test found elevated fibrinogen (4.15 g/L) and D-dimer (82.20 mg/LFEU). The workup for allergic, parasitic, rheumatologic, and immunologic diseases was unremarkable. Chest computed tomography (CT) found bilateral patchy clouding opacity and a small pleural effusion. Abdominal ultrasound scan was normal. Histopathology from the necrotic lesion found hyperkeratosis of the epidermis, mild hypertrophy of the stratum spinosum, localized massive necrosis and hemorrhage in the dermis with infiltration of marked lymphocytes, histiocytes, and eosinophils (Fig 1, B).

From the Department of Dermatology, Southwest Hospital, The Third Military Medical University^a; Distinct Clinic, China^b; Department of Dermatology and Allergy, Technische Universität München^c; and the Department of Dermatology, The Third Affiliated Hospital of Chongqing Medical University (Gener Hospital).^d

Drs Wang and Zhong contributed equally to this work.

Funding sources: None.

Conflicts of interest: None disclosed.

Correspondence to: Zhiqiang Song, MD, PhD, Department of Dermatology, Southwest Hospital, The Third Military Medical University 400038, Chongqing, China. E-mail: drsongzq@hotmail.com.

Professor Fei Hao, MD, PhD, Department of Dermatology, The third affiliated hospital of Chongqing Medical University (Gener Hospital), 401120 Chongqing, China. E-mail: haofei62@medmail.com.cn.

JAAD Case Reports 2019;5:1041-4.

2352-5126

© 2019 Published by Elsevier on behalf of the American Academy of Dermatology, Inc. This is an open access article under the CC BY-NC-ND license (<http://creativecommons.org/licenses/by-nc-nd/4.0/>).

<https://doi.org/10.1016/j.jidcr.2019.07.009>

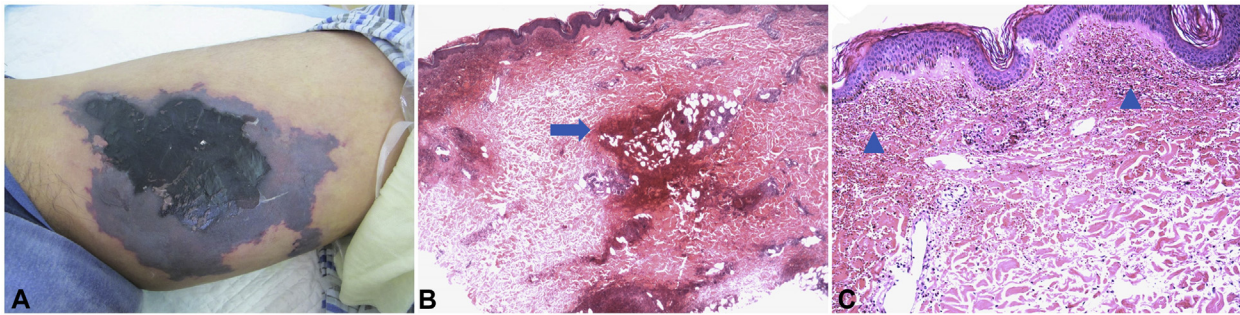

Fig 1. Cutaneous and pathologic findings of HES_r. **A**, Cutaneous necrosis on the left thigh. Histopathology. **B**, Necrosis and hemorrhage in dermal (*arrows*). **C**, Perivascular inflammation with marked lymphocytes, histiocytes, and eosinophils (*arrowheads*).

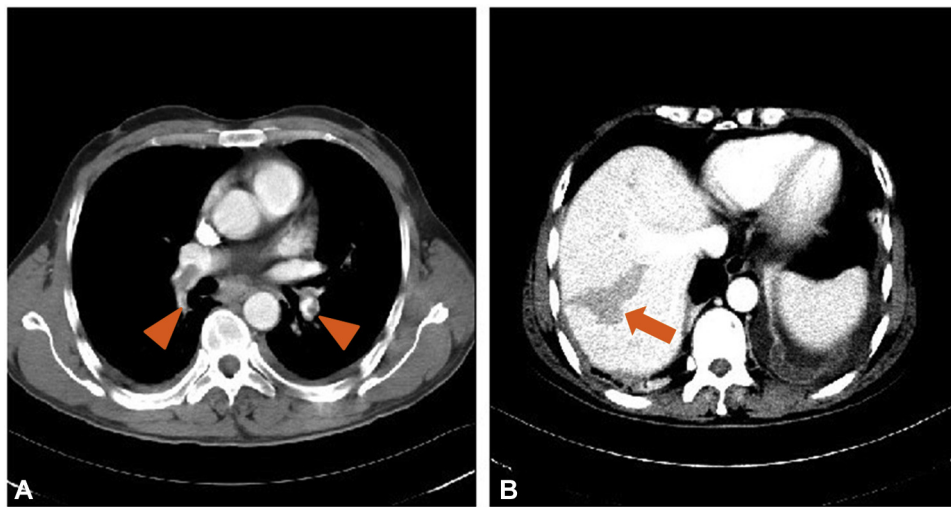

Fig 2. CT scan of chest and abdomen. **A**, Pulmonary embolism (*arrowheads*) and **B**, liver embolism (*arrows*).

The bone marrow aspiration showed a high ratio of eosinophils to leukocytes (27.5%).

Under the suspect diagnosis of HES_r, the patient was treated with methylprednisolone, 40 mg/d for 5 days, with decreased eosinophils. Because of aggravation of the right chest pain, especially with inhalation, and fever (38.6°C), enhanced chest CT confirmed PE and liver infarction (Fig 2, A and B). An ultrasound scan of the lower extremity showed thrombosis of the left great saphenous vein, superficial femoral vein, popliteal vein, and posterior tibial vein. Ultrasonography of the heart, abdomen, and vascular neck was normal. Because of multiorgan thrombosis, the patient was treated with pulmonary thrombolysis, left lower extremity venous mesh implantation, low-molecular-weight heparin followed by rivaroxaban (20 mg/d) and aspirin (100 mg/d), and methylprednisolone (40 mg/d) for hypereosinophilia. Three days later, chest pain and

cough with bloody sputum resolved without fever and shortness of breath. CT pulmonary angiography found the dissolution of pulmonary thrombi after therapy. One week later, the eosinophil and platelet levels returned to normal (eosinophils, 5.0%, $0.55 \times 10^9/L$; platelet, $109 \times 10^9/L$). Aspirin was discontinued after 1 week. The skin necrosis on the left thigh healed with skin grafting in late July. The doses of methylprednisolone were tapered to stop, but rivaroxaban continued. The patient was asymptomatic with normal eosinophil count and no new formation of embolism during the subsequent 5-year follow-up. The laboratory information, complications, and the treatment modalities during the course of the disease are displayed in Table I.

DISCUSSION

In 2011, the International Cooperative Working Group on Eosinophil Disorders modified the old

Table 1. Patient characteristics during the course of the disease

| | Before admission (04/2013) | On admission (24/5/2013) | At the first week of corticosteroid treatment (30/5/2013) | At the beginning of CDT and anticoagulant treatment (03/06/2013) | At 10 d of anticoagulant treatment (11/06/2013) |
|---------------------------------|-------------------------------|---|---|--|--|
| Leukocyte count | 12.77 × 10 ⁹ /L | 36.59 × 10 ⁹ /L | 23.08 × 10 ⁹ /L | 12.36 × 10 ⁹ /L | 10.93 × 10 ⁹ /L |
| EO% | 8.80% | 57.80% | 36.50% | 34.50% | 5.00% |
| Eosinophil count | Absence | 21.15 × 10 ⁹ /L | 8.42 × 10 ⁹ /L | 4.27 × 10 ⁹ /L | 0.55 × 10 ⁹ /L |
| Platelet count | Absence | 19 × 10 ⁹ /L | 35 × 10 ⁹ /L | 94 × 10 ⁹ /L | 109 × 10 ⁹ /L |
| Coagulative function | Normal | APTT 34.60 sec Fibrinogen (4.15 g/L) | APTT 34.80 sec Fibrinogen (4.06 g/L) | APTT32.60 sec Fibrinogen (4.15 g/L) | Normal |
| New thrombus and/or embolism | | D-dimer (82.20 mg/L FEU) No | D-dimer (Not detectable) Pulmonary embolism and liver infarction | D-dimer (2.34 mg/L FEU) No | D-dimer (19.79 mg/L FEU) No |
| Skin lesion | Nodule | Necrosis 20 cm × 18 cm | Left lower extremity venous thrombosis Without expanding | Without expanding Aspirin (100 mg/d) LMWH | Without expanding Aspirin (100 mg/d) Rivaroxaban (20 mg/d) |
| Antiplatelet therapy | | | | | |
| Anticoagulant therapy | | | | | |

CDT, Catheter-directed thrombolysis; LMWH, low-molecular-weight heparin.

criteria of HES combining blood HE or tissue HE associated with HE-related organ damage and proposed a new classification to delineate various forms of HES, including neoplastic HES, reactive HES, and HES_I. Our case fulfilled the criteria with bone marrow and tissue lesions, eosinophilic infiltration, organ damage, and peripheral blood hyper eosinophilia (>1.5 × 10⁹/L), except the duration. Although hyper eosinophilia lasting not less than 6 months or present on 2 examinations (interval ≥ 1 month) is required for the diagnosis,² in the case of evolving life-threatening end-organ damage such as PE, the diagnosis of HES can be made immediately to avoid delay in therapy.³ Because all the other examinations excluded parasitic infections, adverse drug reactions, and inflammatory or neoplastic diseases, and decrease of hyper eosinophilia by GCs showed the current patient had HES_I, neoplastic HES or reactive HES can be excluded.

Cutaneous necrosis was the initial clue to the thromboembolic complications in our case.⁴ Differential diagnosis may include eosinophilic granulomatosis with polyangiitis, purpura fulminans, and eosinophilic cellulitis. Arterial thrombosis (45%) was the most frequent thrombotic complication in HES, whereas venous and mixed arteriovenous thromboses were 28% and 27%, respectively.⁵ Mortality is attributed to cardiac dysfunction (33%), infection (20%), unrelated malignancy (20%), thromboembolic phenomena (13%), and vascular disease (13%).⁶

The pathogenesis of thrombosis in HES is elusive. Hypercoagulability may be associated with eosinophilic infiltration. Eosinophils contain granular proteins such as major basic protein, eosinophil cationic protein, eosinophil peroxidase, platelet-activating factor, and cytokines, especially interleukin (IL-5), which is crucial for eosinophil maturation and activation. All of these can again modify platelet function, stimulate activation of factor XII, activate platelets, and reduce the anticoagulating function of heparin and tryptase.^{7,8} Although eosinophilia may be the primary cause of hypercoagulability and a thromboembolic event, other potential factors, including acquired or genetic causes, and enhanced tissue factor expression by blood eosinophils, may contribute to increase the thrombotic risk.⁹

GCs remain the first-line therapy for HES_I, which is effective in reducing eosinophils and slowing and preventing end-organ damage. The mechanism is to interfere with the transcription of proinflammatory genes necessary for eosinophil maturation, proliferation, migration, and chemoattraction. Although our patient's blood eosinophil counts decreased dramatically during the first week, the progression of

thromboembolism was not prevented. Additionally, hydroxyurea or interferon- α can be used as second-line agents for HES_I. Eosinophil-targeted bi-therapeutics such as anti-IL-5 antibodies (mepolizumab and reslizumab), which are critical for eosinophil maturation and activation, appear promising in HES_I. Anti-Siglec-8-targeting antibody (AK002) and anti-IL-5R α monoclonal antibody (Benralizumab) have been shown to lower eosinophil numbers, but more randomized trials are needed to confirm efficacy in HES.¹⁰ Because pulmonary thrombosis is one of the major causes of death in HES, its prevention and treatment are urgent. Whether to use anticoagulation is still controversial, and anticoagulation should be considered for high-risk patients in the treatment of the potentially fatal complication.

Cutaneous necrosis in patients with HES warrants careful check for the possibility of thrombosis. Activation and aggregation of eosinophils, platelet activation, and coagulation possibly lead to tissue damage. The timely interventions with thrombolytic agents, the early use of corticosteroids, and anticoagulation therapy should be considered to prevent more widespread thromboembolism.

REFERENCES

1. Noh HR, Magpantay GG. Hypereosinophilic syndrome. *Allergy Asthma Proc.* 2017;38:78-81.
2. Kahn JE, Groh M, Lefevre G. (A critical appraisal of) classification of hypereosinophilic disorders. *Front Med (Lausanne).* 2017;4:216.
3. Akuthota P, Weller PF. Spectrum of eosinophilic end-organ manifestations. *Immunol Allergy Clin North Am.* 2015;35:403-411.
4. Jang KA, Lim YS, Choi JH, Sung KJ, Moon KC, Koh JK. Hypereosinophilic syndrome presenting as cutaneous necrotizing eosinophilic vasculitis and Raynaud's phenomenon complicated by digital gangrene. *Br J Dermatol.* 2000;143(3):641-644.
5. Maino A, Rossio R, Cugno M, Marzano AV, Tedeschi A. Hypereosinophilic syndrome, Churg-Strauss syndrome and parasitic diseases: possible links between eosinophilia and thrombosis. *Curr Vasc Pharmacol.* 2012;10:670-675.
6. Podjasek JC, Butterfield JH. Mortality in hypereosinophilic syndrome: 19 years of experience at Mayo Clinic with a review of the literature. *Leuk Res.* 2013;37:392-395.
7. Fujita K, Ishimaru H, Hatta K, Kobashi Y. Hypereosinophilic syndrome as a cause of fatal thrombosis: two case reports with histological study. *J Thromb Thrombolysis.* 2015;40:255-259.
8. van der Hulle T, Tan M, den Exter PL, et al. Recurrence risk after anticoagulant treatment of limited duration for late, second venous thromboembolism. *Haematologica.* 2015;100:188-193.
9. Cugno M, Marzano AV, Lorini M, Carbonelli V, Tedeschi A. Enhanced tissue factor expression by blood eosinophils from patients with hypereosinophilia: a possible link with thrombosis. *PLoS one.* 2014;9:e111862.
10. Dispenza MC, Bochner BS. Diagnosis and novel approaches to the treatment of hypereosinophilic syndromes. *Curr Hematol Malig Rep.* 2018;13:191-201.