# Brief Report

# Ischaemic stroke with intact atrial septum – exclude arteriovenous malformations

Friederike Doering, Andreas Eicken, John Hess

Department of Pediatric Cardiology and Congenital Heart Disease, Deutsches Herzzentrum München, Technische Universität München, München, Germany

Abstract A 44-year-old woman was referred to our centre for interventional cardiac catheterisation. The diagnostic work-up after a preceding ischaemic stroke led to the assumption of a patent foramen ovale due to a positive bubble study. Before the planned percutaneous closure of the patent foramen ovale, we performed a second bubble study, which showed an intact atrial septum. However, after two to three heart cycles bubbles could be detected in the left atrium, assuming a right-to-left shunt of an extracardiac origin most likely in the lung. We therefore performed cardiac catheterisation, yielding a pulmonary arteriovenous malformation in the lower lobe of the right lung. This was successfully closed interventionally by placing a Cook coil, as well as several plugs into the malformation and feeding vessels.

Received: 25 February 2012; Accepted: 11 November 2012; First published online: 25 January 2013

Percutanous closure of a patent foramen ovale in patients having suffered from an ischaemic stroke is a treatment option. We report on successful closure of a pulmonary arteriovenous malformation in a young adult after an ischaemic stroke with suspected patent foramen ovale.

## Case report

A 44-year-old woman with an ischaemic stroke was referred for catheter-interventional patent foramen ovale closure. The medical history revealed recurrent epistaxis and an iron-deficiency anaemia. On cerebral magnetic resonance imaging, additional older ischaemic lesions were seen. Her transcutaneous oxygen saturation was slightly decreased (94%), her haemo-globin was 10.1 g/dl, and her thrombocyte count was in the normal range. On trans-oesophageal echocardiography, the interatrial septum was intact. However, during an echocontrast study a significant amount of air bubbles were seen in the left atrium after

three cardiac cycles. A right-to-left shunt of an extracardiac origin was suspected. Angiography revealed an arteriovenous malformation in the lower lobe of the right lung (Fig 1). Through a 6 F coronary guide catheter, a total of three Amplatzer vascular plugs I (6, 8, and 12 mm; AGA/St. Jude Medical, St. Paul, Minnesota, United States of America), a single vascular plug II (6 mm), and a detachable coil (8/5; Cook Ireland Limited, Limerick, Ireland) were deliverd into the feeding vessels. This led to complete occlusion of the arteriovenous malformation (Fig 2). The transcutaneous oxygen saturation improved to 99% after the closure of the pulmonary arteriovenous malformation, and the patient was discharged home on the following day.

## Discussion

This case report shows that in a patient with ischaemic stroke, intact interatrial septum and positive bubble test for a right-to-left shunt, the underlying disease could be a pulmonary arteriovenous malformation.<sup>1</sup> Retrospectively, the pulmonary arteriovenous malformation is the most probable cause for the ischaemic cerebral incidents in our patient.

Correspondence to. Dr med. F. Doering, Department of Pediatric Cardiology and Congenital Heart Disease, Deutsches Herzzentrum München, Technische Universität München, Lazarettstrasse 36, 80636 München, Germany. Tel: 0049 89 1218 3305; Fax: 0049 89 1218 3333; E-mail: doering-f@web.de

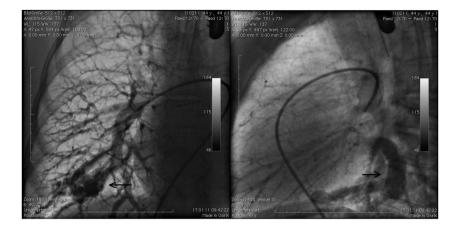

#### Figure 1.

The angiogram shows a large pulmonary arteriovenous malformation in the right lower lobe with a significant right-to-left shunt. Left side – anteroposterior projection; right side – lateral projection

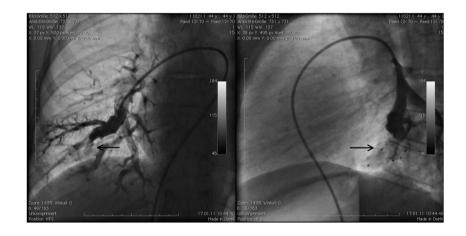

#### Figure 2.

The angiogram after successful closure shows complete occlusion of the pulmonary arteriovenous malformation with no right-to-left shunt. Left side – anteroposterior projection; right side – lateral projection.

The combination of epistaxis, iron deficiency, anaemia, and pulmonary arteriovenous malformation led to the diagnosis of hereditary haemorrhagic teleangiectasia, validated by the mutation in the endoglin gene – hereditary haemorrhagic teleangiectasia type 1.

Catheter-interventional treatment of pulmonary arteriovenous malformations has proven to be safe and effective<sup>2-5</sup> and is recommended for all adults with pulmonary arteriovenous malformations and children with symptomatic pulmonary arteriovenous malformations.<sup>6</sup>

Hereditary haemorrhagic telangiectasia is a vascular disorder due to gene mutations with autosomal-dominant inheritance. So far, mutations in the endoglin gene and activin receptor-like kinase gene have been discovered, resulting in hereditary haemorrhagic telangiectasia type 1 and 2 with slightly differing phenotypes.<sup>7</sup> Moreover,

hereditary haemorrhagic telangiectasia in association with juvenile polyposis is linked to the mutation of Smad4. Further genes are under investigation, probably resulting in more subtypes.<sup>7</sup> Hereditary haemorrhagic telangiectasia is being diagnosed clinically via the Curaçao Criteria where four criteria – epistaxis, telangiectasia, visceral lesions, and positive family history for hereditary haemorrhagic telangiectasia - are being taken into consideration; three criteria make the diagnosis definite, two possible, and one unlikely.<sup>8</sup> If the clinical diagnosis of hereditary haemorrhagic telangiectasia is confirmed, then genetic testing is recommended to identify the causative mutation and help establish the diagnosis in other – especially asymptomatic – family members.<sup>6</sup>

Owing to the fact that there is a strong association between pulmonary arteriovenous malformations and

hereditary haemorrhagic telangiectasia, the detection of the former should always lead to a search for the diagnosis of the latter.<sup>9</sup>

Through molecular analysis, a mutation in the endoglin gene was detected in our patient, thus placing her in the subtype hereditary haemorrhagic telangiectasia type 1. Studies have shown that endoglin mutation is highly associated with pulmonary arteriovenous malformations, as well as with cerebral arteriovenous malformations.<sup>7</sup> Current international guidelines for hereditary haemorrhagic telangiectasia recommend routine screening for pulmonary arteriovenous malformations in all patients with suspected hereditary haemorrhagic telangiectasia,<sup>6</sup> as they bear the risk of causing severe neurological problems such as ischaemic stroke or brain abscess.<sup>2</sup> Therefore, contrast echocardiography should be performed to unveil these vascular abnormalities and refer the patient to the recommended management, which is embolotherapy.<sup>6</sup> It has been shown that even small pulmonary arteriovenous malformations can be the cause for ischaemic stroke.<sup>10</sup> This makes screening for pulmonary arteriovenous malformations and closure even more important. In addition, a considerable number of patients with hereditary haemorrhagic telangiectasia and pulmonary arteriovenous malformations are undiagnosed at the time of the ischaemic stroke as was the case in our patient. This emphasises that the event of an ischaemic attack/stroke in a young adult should give rise to a diagnostic work-up covering congenital malformations of the heart, for example patent foramen ovale, acquired cardiac lesions, haematologic abnormalities, as well as vascular lesions such as pulmonary arteriovenous malformations – highly suspicious for hereditary haemorrhagic telangiectasia.

#### References

- 1. Morier J, Goncalves-Matoso V, Michel P. Multiple pulmonary arteriovenous malformations in hereditary haemorrhagic telangiectasia complicated by embolic strokes. Arch Neurol 2011; 68: 672.
- Letourneau-Guillon L, Faughnan ME, Soulez G, et al. Embolization of pulmonary arteriovenous malformations with Amplatzer vascular plugs: safety and midterm effectiveness. J Vasc Interv Radiol 2010; 21: 649–656.
- Hart JL, Aldin Z, Braude P, Shovlin CL, Jackson J. Embolization of pulmonary arteriovenous malformations using the Amplatzer vascular plug: successful treatment of 69 consecutive patients. Eur Radiol 2010; 20: 2663–2670.
- Remy-Jardin M, Dumont P, Brillet PY, Dupuis P, Duhamel A, Remy J. Pulmonary arteriovenous malformations treated with embolotherapy: helical CT evaluation of long-term effectiveness after 2–21-year follow-up. Radiology 2006; 239: 576–585.
- Gupta S, Faughnan ME, Bayoumi AM. Embolization for pulmonary arteriovenous malformation in hereditary haemorrhagic telangiectasia: a decision analysis. Chest 2009; 136: 849–858.
- Faughnan ME, Palda VA, Garcia-Tsao G, et al. International guidelines for the diagnosis and management of hereditary hemorrhagic telangiectasia. J Med Genet 2011; 48: 73–87.
- Govani FS, Shovlin CL. Hereditary haemorrhagic telangiectasia: a clinical and scientific review. Eur J Hum Genet 2009; 17: 860–871.
- Shovlin CL, Guttmacher AE, Buscarini E, et al. Diagnostic criteria for hereditary haemorrhagic telangiectasia (Rendu-Osler-Weber syndrome). Am J Med Genet 2000; 91: 66–67.
- 9. Kurshid I, Downie G. Pulmonary arteriovenous malformation. Postgrad Med J 2002; 78: 191–197.
- Shovlin CL, Jackson JE, Bamford KB, et al. Primary determinants of ischaemic stroke/brain abscess risks are independent of severity of pulmonary arteriovenous malformations in hereditary haemorrhagic telangiectasia. Thorax 2008; 63: 259–266.