White-matter lesions drive deep gray-matter atrophy in early multiple sclerosis: support from structural MRI

Multiple Sclerosis Journal
19(11) 1485–1492

© The Author(s) 2013
Reprints and permissions:
sagepub.co.uk/journalsPermissions.nav
DOI: 10.1177/1352458513478673
msj.sagepub.com

SSAGE

Mark Mühlau¹, Dorothea Buck¹, Annette Förschler², Christine C Boucard¹, Milan Arsic¹, Paul Schmidt^{1,3}, Christian Gaser^{4,5}, Achim Berthele¹, Muna Hoshi¹, Angela Jochim¹, Helena Kronsbein¹, Claus Zimmer², Bernhard Hemmer¹ and Rüdiger Ilg¹

Abstract

Background: In MS, the relationship between lesions within cerebral white matter (WM) and atrophy within deep gray matter (GM) is unclear.

Objective: To investigate the spatial relationship between WM lesions and deep GM atrophy.

Methods: We performed a cross-sectional structural magnetic resonance imaging (MRI) study (3 Tesla) in 249 patients with clinically-isolated syndrome or relapsing–remitting MS (Expanded Disability Status Scale score: median, I.0; range, 0–4) and in 49 healthy controls. Preprocessing of TI-weighted and fluid-attenuated T2-weighted images resulted in normalized GM images and WM lesion probability maps. We performed two voxel-wise analyses: I. We localized GM atrophy and confirmed that it is most pronounced within deep GM; 2. We searched for a spatial relationship between WM lesions and deep GM atrophy; to this end we analyzed WM lesion probability maps by voxel-wise multiple regression, including four variables derived from maxima of regional deep GM atrophy (caudate and pulvinar, each left and right).

Results: Atrophy of each deep GM region was explained by ipsilateral WM lesion probability, in the area most densely connected to the respective deep GM region.

Conclusion: We demonstrated that WM lesions and deep GM atrophy are spatially related. Our results are best compatible with the hypothesis that WM lesions contribute to deep GM atrophy through axonal pathology.

Keywords

Multiple sclerosis, relapsing-remitting multiple sclerosis, clinically-isolated syndrome, magnetic resonance imaging, voxel-based morphometry, gray-matter atrophy, white-matter lesions, brain damage

Date received: 4th October 2012; accepted: 18th January 2013

Introduction

Demyelinating lesions within cerebral white matter (WM), as visible in T2-weighted (w) magnetic resonance images (MRIs) are the most striking finding in multiple sclerosis (MS) and they have become the most important paraclinical criterion for its diagnosis. ^{1,2} Intriguingly, cerebral gray matter (GM) changes are also observed in MS, even in the early stages. ³ Yet there is an inconsistency between the histopathological and MRI studies: In histopathological studies, MS pathology (i.e. lymphocyte-driven inflammation, demyelination, axonal transection and remyelination) is reported to occur within the cortical GM primarily, ⁴ and to occur less frequently or in later stages in deep GM, ³ although mere measurements of neuronal counts yield considerable

neuronal loss in the thalamus.⁵ In contrast, MRI studies applying voxel-based morphometry (VBM)⁶ thus analyzing

¹Department of Neurology, Technische Universität München, Munich, Germany

²Department of Neuroradiology, Technische Universität München, Munich, Germany.

³Department of Statistics, Ludwig-Maximilians-University München, Munich, Germany.

⁴Department of Neurology, Friedrich-Schiller-University, Jena, Germany. ⁵Department of Psychiatry, Friedrich-Schiller-University, Jena, Germany.

Corresponding author:

Mark Mühlau, Department of Neurology, Klinikum rechts der Isar, Technische Universität München, Ismaningerstrasse 22, D-81675 Munich, Germany.

Email: muehlau@lrz.tum.de

both cortical and deep GM, mostly detect a marked accentuation of atrophy within deep GM, particularly in patients with clinically-isolated syndrome (CIS), a state of high risk for conversion to clinically-definitive MS.^{7,8} Consequently, deep GM atrophy, as detectable with MRI even in early stages of MS, is postulated not to reflect direct damage from MS pathology, but to result from the disconnection via axonal transection⁹ within WM lesions (WMLs), leading to degeneration along the axonal projections. 10,11 This assumption is further justified by the finding that GM atrophy of the lateral geniculate body correlates with lesion probability within the optic radiation.¹¹ Moreover, WMLs not only occur more frequently within than outside of the tracts connecting to the thalamus, but WMLs also correlate with thalamic volume. 10 On the other hand, others demonstrate a temporal, but not a spatial, association of WML occurrence and GM loss^{12,13} or do not find any spatial relationships between WMLs and GM atrophy.14

Aiming at defining the role of WMLs for deep GM atrophy, our goals were to confirm that there was pronounced atrophy within the deep GM and to study the spatial relationship of WMLs and deep GM atrophy in a large cohort of patients with early MS. We reasoned as follows: If deep GM atrophy resulted from disconnection, GM atrophy of one region would to be explained by WMLs within tracts connecting to it. This would also imply the occurrence of anatomically-plausible distance effects; that is, that WMLs cause GM atrophy within distant, but connected, regions. Alternatively, GM atrophy and WMLs could reflect the spread of inflammation from WMLs to bordering GM, or represent concurrent events that would be independent across space. ¹⁵

Materials and methods

Patients and healthy controls

This study was approved by the local ethics committee. As our aim was to investigate the spatial relationship between WMLs and GM atrophy in CIS and early MS, we prespecified the following inclusion criteria: an Expanded Disability Status Scale (EDSS) score between 0 and 4; relapsing-remitting MS (RRMS)² or CIS; CIS was defined as one clinical event suggestive of demyelination and at least 2 clinically-silent cerebral WMLs that are compatible with RRMS,² and are at least 3 mm in diameter. We included the MRI scans of 249 patients (168 RRMS and 81 CIS) from one MS center, the Klinikum rechts der Isar in Munich, Germany. The time from the first day of the latest clinical event to the MRI scan was at least 30 days. To hasten their recovery from a clinical event, 71 patients received corticosteroids (maximum dose: 1g methylprednisolone IV for 5 days, followed by oral methylprednisolone for 10 days beginning with 100mg, which was tapered by 20mg every other day). Moreover, we analyzed the existing images of 49 healthy controls (HCs) that had participated in other

imaging studies of our institution. The demographic features of our study population, including immunomodulatory therapy, are summarized in Table 1.

All brain images were acquired on the same 3T scanner (Achieva, Philips, Netherlands). We used two 3-dimensional sequences: (a) gradient echo T1w; orientation, 170 contiguous sagittal 1mm slices; field of view, 240×240 mm; voxel size, 1.0×1.0×1.0 mm³; TR, 9 ms; TE, 4 ms; and (b) turbospin echo T2w FLAIR; orientation, 144 contiguous axial 1.5 mm slices; field of view, 230×185 mm; voxel size, 1.0×1.0×1.5 mm³; TR, 10⁴ ms; TE, 140 ms; TI, 2750 ms.

Image pre-processing

We used SPM8 software (http://www.fil.ion.ucl.ac.uk/spm) and its toolbox VBM8 (http://dbm.neuro.uni-jena.de/ vbm8). Recently, we extended VBM8 by Lesion Segmentation Tool (LST; http://www.applied-statistics.de/ lst.html).16 We used the default options of SPM8, VBM8 and LST, unless indicated otherwise. After co-registration, T1w and FLAIR images were used for the segmentation of T2-hyperintense WMLs by LST. Operating in original ("native") space, this procedure¹⁶ generated one binary lesion image of the WMLs present, per subject. Next, lesion voxels were removed from the T1w images and filled with values approximating normal WM intensity, as proposed recently,17 so that the GM content of the resulting T1w images could be analyzed next, across the whole brain by VBM, without a relevant impact of WMLs. 17-19 The refilled T1w images were normalized and segmented into GM and WM by VBM8, which has proved an effective preprocessing pipeline,²⁰ including high-dimensional warping ("DARTEL").21 The resulting GM and WM images were modulated,²² accounting only for nonlinear volume changes.²⁰ Finally, the GM images were smoothed with a Gaussian kernel of 6 mm, in order not to miss the changes of small structures. Binary lesion images were normalized by applying the deformation field, derived from the refilled T1 images. Normalized lesion images were blurred by a Gaussian kernel of 12 mm, as was recently proposed. 11 These normalized and blurred lesion images are referred to as WML probability maps (LPMs). 11,23

Global volumes

For the calculation of total WM lesion volume (LV), voxel values of unsmoothed normalized lesion maps were summed up. Global volumes of GM and WM were calculated by summing up the voxel values of the unsmoothed modulated GM and WM images. To calculate global values of deep and cortical GM, values were separately summed up within a mask of deep and cortical GM. To create the cortical mask, we removed deep GM from the GM template 6 of VBM8, using commercial software (Amira 5.3.3, Visage Imaging), then binarized the remainder (threshold, 0.1) and added a 3 mm margin, by using

Mühlau et al. 1487

Table 1. Demographic features and global imaging parameters of the study population.

	Healthy controls	Patients	Decline (%)	P value (group comparison)
N	49	249	n/a	n/a
Age	36.4 ± 13.0 (20–59)	36.8 ± 10.7 (18–68)	n/a	n.s.
Sex (male/female)	16/33 (33/67%)	87/162 (35/65%)	n/a	n.s.
CIS/RRMS	n/a	81/168	n/a	n/a
EDSS	n.d.	1.4±1.0 (0–4.0) Median: 1.0	n/a	n/a
Corticosteroids in the previous 30 days	0	71 (29%)	n/a	n/a
Immunomodulatory therapy ^a	0	108 (43%)	n/a	n/a
Deep	29.2 ± 3.28	27.2 ± 4.17	6.6	0.002
gray matter (ml)	(21.5-36.0)	(14.1-36.3)		
Cortical	807 ± 51.6	784 ± 52.3	2.9	0.005
gray matter (ml)	(672-890)	(629–918)		
White matter (ml)	684 ± 41.9 (591–774)	670 ± 45.6 (508–852)	1.9	0.056
Lesion volume (ml)	0.17 ± 0.45 (0–2.3) Median: <0.1	5.7 ± 8.9 (0.02–50) Median: 2.1	n/a	< 0.0001

CIS: clinically-isolated syndrome; n/a: not applicable; n.d.: not determined; n.s.: not significant (*P* value > 0.1); RRMS: relapsing–remitting multiple sclerosis. Mean values ± standard deviations as well as ranges (minimum–maximum) are given.

P values were derived from Fisher's exact test for the analysis of sex and t-tests otherwise. ^aTherapies (n patients): intramuscular interferon beta-1a (37), subcutaneous interferon beta-1a (12), glatiramer acetate (16), natalizumab (18), azathioprine (1), intravenous immunoglobulin (1).

freely available software (FMRIB Software Library, www. fmrib.ox.ac.uk/fsl/). We used the Wake Forest University atlas (http://fmri.wfubmc.edu/software/PickAtlas) to create the deep GM mask: we chose the binary masks of the caudate nucleus, putamen and thalamus; dilated each of the three (dilation value, 1) and created a single mask. Global volumes were analyzed by the use of standard software (IBM SPSS Statistics, version 19). For group comparisons, we used *t*-tests. We also analyzed the effect of the global volumes (WM LV, WM, cortical and deep GM) on EDSS, by one ordinal logistic regression model. As explaining variables, we included the four volumes, as well as age and sex.

Voxel-wise data analyses

Statistical models, thresholds and atlases. SPM8 enables univariate MRI data analysis based on a voxel-wise general linear model (GLM), in which each voxel value constitutes the response (dependent) variable. For each explanatory (independent) variable (e.g. behavioral data, age, sex or other imaging parameters), a ß value is estimated, to which weights can be attributed. Within this framework, standard statistical tests can be realized, if they are special cases of the GLM (e.g. *t*-test and multiple linear regression). Of note, results are corrected for variance explained by nuisance variables.²⁴

To account for multiple statistical tests across voxels, we applied a height threshold of 0.05 family-wise error corrected (voxel level) as implemented in SPM8.²⁵ Only once, this threshold did not reveal significant voxels; so we relaxed the height threshold (voxel level) to 0.001 uncorrected, in this case, which will be clearly indicated. Finally, results were attributed to anatomical regions by atlases, as implemented in the FMRIB Software Library.

Spatial distribution of gray-matter atrophy. We performed two voxel-wise analyses:

- 1. To compare the patients with HCs, we applied the *t*-test extended by the nuisance variables of age and sex, as both variables exert a substantial influence on GM.²²
- 2. To correlate GM atrophy with WM LV, we only analyzed the patients by one multiple linear regression model, which included total WM LV as a variable of interest that was weighted minus 1 (decreasing GM, with increasing WM LV). As nuisance variables, we included age, sex, immunomodulatory therapy (no, 0; yes, 1) and corticosteroid administration in the previous 30 days (no, 0; yes, 1), to covary out any potential influence of these parameters.

White-matter lesion probability to explain regional deep graymatter atrophy. In preparation, voxel values of four regional

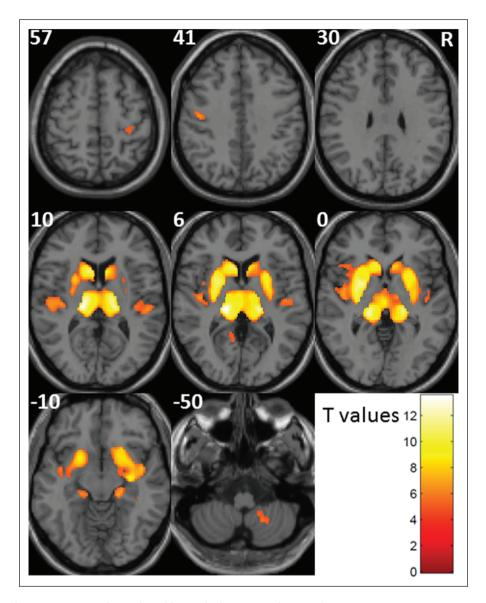

Figure 1. Regional gray-matter atrophy, explained by total white-matter lesion volume. Regions of decreasing gray matter with increasing total white-matter lesion volume are shown. Axial slices are projected onto the SPM template. The smoothed GM images were subjected to a multiple linear regression model, with the variable of interest of total WM LV (weight, minus I) and the nuisance variables of age, sex, immunomodulatory therapy and corticosteroid administration in the previous 30 days (weights: -1, 0, 0, 0, 0). The height threshold (voxel level) was set to a P < 0.05, family-wise error corrected. Only voxels are shown that show a gray matter probability of more than 0.3, according to the tissue probability map of SPM8. Increasing significance is color-coded according to the bar in the right lower corner. MNI coordinates are indicated in the left upper corners. The right side of the image is indicated by the letter "R" (neurological convention). GM: gray matter; LV: lesion volume; MNI: Montreal Neurological Institute; R: right; SPM: Statistical Parametric Maps; WM: white matter.

maxima of deep GM atrophy (derived from the correlation analysis with total WM LV) were extracted (caudate and pulvinar, each left and right) by the plot function of SPM8, which adjusts voxel values for the nuisance variables. Next, we subjected all four variables to one voxel-wise multiple linear regression model, in order to identify region-specific WML probability. Six contrasts were calculated. Again, the variables of interest were weighted minus 1. In the first four contrasts, only one variable was weighted (caudate and pulvinar, each left and right). Of note, WM areas identified this way specifically explain GM atrophy of the weighted

region, because the model controls for variance explained by the other three GM regions, so that these can be interpreted as control regions. In contrasts numbered 5 and 6, we searched for distance effects, by weighting two variables. Of note, when weighting two variables minus 1, voxels are only identified if the sum of the respective two β values is significantly lower than 0. Hence, two scenarios are possible:

1. If there were no lesion location explaining GM atrophy of both weighted regions, we would expect to

Mühlau et al. 1489

Table 2. Grav	/-matter atrophy	in patients	with clinically	v isolated s	yndrome or mult	iple sclerosis.
---------------	------------------	-------------	-----------------	--------------	-----------------	-----------------

Anatomical region	MNI co	ordi	nates of pea	ks Z values of peaks	Cluster size (mm³)
Pulvinar L	-18 -	-24	8	13	70126
Pulvinar R	17 -	-24	9	12	
Putamen L	-26	0	2	П	
Putamen R	26	8	5	9	
Caudate L	-11	17	9	П	
Caudate R	9	20	3	8	
Primary auditory cortex, TE I.0, L	-45 -	-14	8	6.5	
Primary auditory cortex, TE 1.0, R	45 -	-18	8	6.0	
Primary motor cortex, BA4p, L	-45 -	-14	41	6.3	668
Primary somatosensory cortex, BA3b (100%) Primary motor cortex, BA4p (31%), R	39 –	- 29	57	5.2	284
Visual cortex, VI, L Cerebellum, lobule VIIIb, L	-II - -I7 -		-	5.2 5.3	203 732

Values were derived from a multiple linear regression model, which included total lesion volume as well as age, sex, immunomodulatory therapy and corticosteroid administration in the previous 30 days (weights: -1, 0, 0, 0, 0; height threshold: 0.05 family-wise error corrected). BA: Brodmann area; L: left; MNI: Montreal Neurological Institute; R: right; TE: temporal.

- identify about the voxels identified after separate weighting of one or the other variable (as described for the first four contrasts).
- In case of distant effects, circumscribed WML probability may explain GM atrophy of both regions, resulting in identification of further regions.

In contrast number 5, we weighted both caudate nuclei. As both regions are connected to the contralateral hemisphere via anterior transcallosal fibers, ²⁶ we expected WML probability within the anterior portion of the corpus callosum, to explain GM atrophy of both caudate nuclei. In contrast 6, we weighted both pulvinar regions. As both regions are connected to the contralateral hemisphere via posterior transcallosal fibers, ²⁷ we expected WML probability within the posterior portion of the corpus callosum to explain GM atrophy of both pulvinar regions. Finally, we repeated estimation of the multiple linear regression model after inclusion of the nuisance variables of age, sex, CIS or RRMS, immunomodulatory therapy and previous corticosteroid administration, to covary out the potential effects of these variables.

Results

Global volumes and spatial distribution of gray-matter atrophy

Global volumes of GM were significantly lower in the patients, as compared to HCs. Atrophy was more pronounced in the deep, rather than in cortical GM. Global WM showed a trend towards decline (Table 1). The ordinal logistic regression model revealed a significant effect on the EDSS score only for WM LV (*P* value, < 0.002) and cortical GM (*P* value, 0.013), but not for deep GM volume (*P* value, 0.914) nor WM volume (*P* value, 0.312). Analyzing the

spatial distribution of GM atrophy, we primarily identified areas of deep GM. As expected, the results derived from the group comparison (not shown) and from the correlation analysis with total WM LV restricted to the patient group (Figure 1, Table 2) greatly resembled each other.

White-matter lesion probability explaining regional deep gray-matter atrophy

Generation of the four variables of regional deep GM atrophy, subjected to the regression analyses of WM LPMs, is illustrated in Figure 2(a) and the corresponding peak voxels are given in Table 2. Results derived from the voxel-wise multiple regression analysis on region-specific WML probability are shown in Figure 2(b), in which different contrasts are arranged in analogy to a contingency table, so that weighted variables are indicated by row and column of each field. When weighting only one variable, we detected ipsilateral WML probability in the area known to be most densely connected to the respective region, namely the frontal lobe when weighting one caudate²⁸ and the posterior parietal lobe when weighting one pulvinar.²⁹ In one case (right caudate), we detected WML probability only after relaxing the significance threshold to 0.001, uncorrected. Weighting both caudate nuclei resulted in WML probability primarily in frontal WM, including one local maximum in the anterior portion of the corpus callosum. Weighting both pulvinar regions revealed wide-spread WML probability, primarily in parietal and occipital WM, including one local maximum in the posterior portion of the corpus callosum. Extension of the GLM by the nuisance variables of age, sex, CIS or RRMS disease, immunomodulatory therapy, and corticosteroid administration in the previous 30 days did not change the results in a meaningful way.

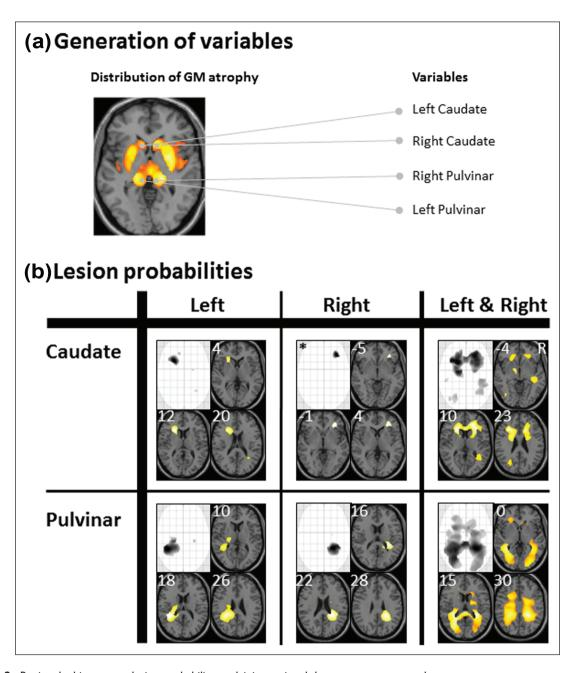

Figure 2. Regional white-matter lesion probability explaining regional deep gray-matter atrophy.

Four variables of regional deep GM atrophy were subjected to one voxel-wise multiple regression model, in order to analyze WM lesion probability. In Figure 2(a), generation of the four variables is illustrated. Peak voxels of the caudate nucleus and pulvinar (each left and right) were derived from the analysis of regional GM atrophy, explained by total WM LV (see Fig. 1). Searching for negative correlations of regional GM atrophy with regional WM lesion probability (decreasing GM with increasing LV), six contrasts were calculated, in which the variables of interest were weighted minus I and the nuisance variables, 0. In Figure 2(b), weighted variables are indicated by the respective row and column, in analogy to a contingency table. For each contrast, the maximum intensity projection and three axial slices are displayed, projected onto the SPM template. Increasing significance is color-coded from dark to light yellow. MNI coordinates are indicated in the left upper corners. The height threshold (voxel level) was set to P < 0.05 family-wise error corrected, with the exception of the upper middle field (right caudate), in which the threshold was relaxed to P < 0.001 uncorrected (marked by an asterisk). Only voxels are shown, which give a WM probability of more than 0.3, according to the tissue probability map of SPM8. GM: gray matter; LV: lesion volume; MNI: Montreal Neurological Institute; SPM: Statistical Parametric Maps; WM: white matter.

Discussion

Aiming at the role of WMLs in deep GM atrophy, we investigated the spatial relationship of WMLs and deep GM atrophy in early MS. First, we analyzed global volumes. As was

demonstrated in previous studies,^{7,8} deep GM showed more atrophy than cortical GM. WM LV showed the strongest effect on the subject's EDSS score. In addition, only cortical GM showed a significant effect on the EDSS score, although atrophy was less pronounced here compared to

Mühlau et al. 1491

deep GM. In other words, only cortical GM atrophy contributes to disability, independent of WM LV. Next, we performed voxel-wise analyses of GM atrophy by both group comparison and correlation with total WM LV within the patient group. In accordance with our analysis of global volume, we found widespread deep GM atrophy. This finding confirmed recent MRI studies applying VBM in CIS patients^{7,8} that were comparable with our cohort, with regard to their level of disability (mean EDSS in both studies, 1.0).

In particular, we aimed to relate the spatial distribution of WMLs and GM atrophy. We focused on both caudate and pulvinar regions, since GM atrophy was most pronounced here. As the caudate, and the pulvinar regions are densely interconnected to several cortical regions, no atlas-based masks of WM tracts connecting these areas are available; therefore, we followed a merely data-driven approach, by correlating WM LPMs with the values of regional GM atrophy. To this end, we extracted the maxima of regional atrophy from the caudate and pulvinar region (each left and right) and subjected all four variables to a single linear multiple regression, in order to identify region-specific WML probability. Our approach must be regarded very conservative as all results demonstrating region-specific WML probability were corrected for the overall atrophy within deep GM, as estimated by at least another two regions. Therefore, it is justified that once, we relaxed the statistical threshold to 0.001 uncorrected, which can still be regarded as conservative.30 Moreover, we repeated estimation of the multiple linear regression model after inclusion of the nuisance variables of age, sex, CIS or RRMS, immunomodulatory therapy and previous corticosteroid administration, although we rated a differential influence of these variables to the four regions under investigation as very unlikely. As expected, we obtained virtually the same results after inclusion of these additional nuisance variables in the model. Each time, region-specific WML probability was localized within the ipsilateral area that is most densely connected to the respective deep GM region. The caudate is most densely connected to the frontal cortex²⁸ and the pulvinar to the posterior parietal cortex,²⁹ which accorded well with our findings of the most significant WML probability in these regions. Furthermore, weighting two variables revealed additional regions of significant WML probability. WML probability within the anterior portion of the corpus callosum explained GM atrophy of both caudate nuclei and WML probability within the posterior portion explained GM atrophy of both pulvinar regions. These findings indicate anatomically plausible distance effects, because both the caudate and pulvinar regions are connected to the contralateral hemisphere by transcallosal fibers.^{26,27} Hence, our results demonstrated not only a spatial correlation of WMLs and deep GM atrophy, but also anatomically plausible distance effects, which can best be explained by axonal transection within WMLs and subsequent degeneration along the axonal projections.

This conclusion may at first seem contradictory to studies demonstrating deep GM atrophy to explain cognitive

decline better than WMLs,^{31,32} yet deep GM atrophy as detectable at T1w MRI may still be the better parameter for assessing disease progression. Inherent to its secondary nature, measurement of deep GM atrophy may quantify WMLs with regard to both destructive power (i.e. axonal transection) and eloquence of location. On the other hand, the T2w signal of WMLs covers only part of MS pathology, as lesions are not specified with regard to active inflammation, demyelination, axonal transection nor remyelination.

We acknowledge the limitations of our study. We cannot rule out that deep GM atrophy in part results from inflammation that spreads from WMLs to bordering deep GM. Furthermore, our cross-sectional study does not indicate the direction of the relationship between WMLs and deep GM atrophy; thus, our data do not rule out the possibility that deep GM pathology causes WMLs, which was also previously considered by others. 10 Yet this notion is incompatible with the commonly held view that active inflammation provides for the formation of WMLs. We will also refrain from extending our conclusions on deep GM to cortical GM. Our finding that cortical, but not deep, GM contributes to disability independent of WM LV, suggests there may be different relationships of cortical and deep GM to WMLs. Most importantly, other MRI sequences, such as double-inversion recovery³³ and histopathological studies have clearly demonstrated direct damage of cortical GM from MS pathology,³ even in the early stages.⁴

In conclusion, we demonstrated an anatomically plausible spatial relationship between WMLs and deep GM atrophy, including distance effects. Hence, our data are compatible with the hypothesis that WMLs contribute to deep GM atrophy most likely through axonal transection, with subsequent degeneration along axonal projections.

Conflict of interest

The authors declare that there are no conflicts of interest.

Disclosures

Mark Mühlau has received research support from Merck Serono, and travel expenses for attending meetings from Bayer and Merck Serono. Dorothea Buck has received honoraria for lecturing, travel expenses for attending meetings and financial support for research from Bayer, Biogen Idec, Merck Serono, Novartis, Sanofi Aventis and Teva Neuroscience. Milan Arsic received research support from Merck Serono. Achim Berthele is a consultant for Biogen Idec, Bayer and Merck Serono; he has received research support from Bayer; he has received honoraria for lecturing from Biogen Idec, Bayer, Merck Serono, Teva Neuroscience and Novartis; he has received travel expenses for attending meetings from Biogen Idec, Merck Serono, Bayer, Teva Neuroscience and Novartis; and he has received Investigator fees for Phase II-IV clinical studies from Biogen Idec, Novartis, Merck Serono and Galapagos. Bernhard Hemmer served on scientific advisory boards for Roche, Biogen Idec, Bayer, Novartis, Merck Serono and Metanomics; he is a consultant for Roche, Biogen Idec, Bayer, Novartis, Merck Serono and Metanomics; he received research support from Novartis, Merck Serono, Biogen Idec and Bayer; he received honoraria for lecturing from Teva Neuroscience, BiogenIdec, Bayer, Novartis and Merck Serono; and he has received travel expenses for attending meetings from Roche, Teva Neuroscience, Biogen Idec, Bayer, Novartis and Merck Serono.

Funding

This work was supported by the German Ministry for Education and Research (BMBF) to B.H., M.M. (German Competence Network Multiple Sclerosis, KKNMS; 01GI0917 and 01GI1307B), and C.G. (grant 01EV07099) as well as by Merck Serono (to MA).

References

- Compston A and Coles A. Multiple sclerosis. *Lancet* 2008; 372: 1502–1517.
- Polman CH, Reingold SC, Edan G, et al. Diagnostic criteria for multiple sclerosis: 2005 Revisions to the "McDonald Criteria." Ann Neurol 2005; 58: 840–846.
- Geurts JJ, Calabrese M, Fisher E, et al. Measurement and clinical effect of grey matter pathology in multiple sclerosis. *Lancet Neurol* 2012; 11: 1082–1092.
- Lucchinetti CF, Popescu BF, Bunyan RF, et al. Inflammatory cortical demyelination in early multiple sclerosis. N Engl J Med 2011; 365: 2188–2197.
- 5. Cifelli A, Arridge M, Jezzard P, et al. Thalamic neurodegeneration in multiple sclerosis. *Ann Neurol* 2002; 52: 650–653.
- Ashburner J and Friston KJ. Voxel-based morphometry—the methods. NeuroImage 2000; 11: 805–821.
- Audoin B, Zaaraoui W, Reuter F, et al. Atrophy mainly affects the limbic system and the deep grey matter at the first stage of multiple sclerosis. J Neurol Neurosurg Psychiatry 2010; 81: 690–695.
- Henry RG, Shieh M, Okuda DT, et al. Regional grey matter atrophy in clinically isolated syndromes at presentation. J Neurol Neurosurg Psychiatry 2008; 79: 1236–1244.
- Trapp BD, Peterson J, Ransohoff RM, et al. Axonal transection in the lesions of multiple sclerosis. N Engl J Med 1998; 338: 278–285.
- Henry RG, Shieh M, Amirbekian B, et al. Connecting white matter injury and thalamic atrophy in clinically isolated syndromes. *J Neurol Sci* 2009; 282: 61–66.
- Sepulcre J, Goni J, Masdeu JC, et al. Contribution of white matter lesions to gray matter atrophy in multiple sclerosis: Evidence from voxel-based analysis of T1 lesions in the visual pathway. *Arch Neurol* 2009; 66: 173–179.
- Bendfeldt K, Blumhagen JO, Egger H, et al. Spatiotemporal distribution pattern of white matter lesion volumes and their association with regional grey matter volume reductions in relapsing -remitting multiple sclerosis. *Hum Brain Mapp* 2010; 31: 1542–1555.
- Bendfeldt K, Blumhagen JO, Egger H, et al. Spatiotemporal distribution pattern of white matter lesion volumes and their association with regional grey matter volume reductions in relapsing–remitting multiple sclerosis. *Hum Brain Mapp* 2010; 31: 1542–1555.
- Antulov R, Carone DA, Bruce J, et al. Regionally distinct white matter lesions do not contribute to regional gray matter atrophy in patients with multiple sclerosis. *J Neuroimag* 2011; 21: 210–218.
- 15. Hasan KM, Walimuni IS, Abid H, et al. Multimodal quantitative magnetic resonance imaging of thalamic development

- and aging across the human lifespan: Implications to neurodegeneration in multiple sclerosis. *J Neurosci* 2011; 31: 16826–16832.
- Schmidt P, Gaser C, Arsic M, et al. An automated tool for detection of FLAIR-hyperintense white-matter lesions in multiple sclerosis. *NeuroImage* 2012; 59: 3774–3783.
- Chard DT, Jackson JS, Miller DH, et al. Reducing the impact of white matter lesions on automated measures of brain gray and white matter volumes. *J Magn Reson Imaging* 2010; 32: 223–228.
- Ceccarelli A, Jackson JS, Tauhid S, et al. The impact of lesion in-painting and registration methods on voxel-based morphometry in detecting regional cerebral gray matter atrophy in multiple sclerosis. *Am J Neuroradiol* 2012; 33: 1579–1585.
- Gelineau-Morel R, Tomassini V, Jenkinson M, et al. The effect of hypointense white matter lesions on automated gray matter segmentation in multiple sclerosis. *Hum Brain Mapp* 2012; 33: 2802–2814
- Bezzola L, Merillat S, Gaser C, et al. Training-induced neural plasticity in golf novices. *J Neurosci* 2011; 31: 12444–12448.
- Ashburner J. A fast diffeomorphic image registration algorithm. NeuroImage 2007; 38: 95–113.
- 22. Good CD, Johnsrude IS, Ashburner J, et al. A voxel-based morphometric study of ageing in 465 normal adult human brains. *NeuroImage* 2001; 14: 21–36.
- 23. Charil A, Zijdenbos AP, Taylor J, et al. Statistical mapping analysis of lesion location and neurological disability in multiple sclerosis: Application to 452 patient data sets. *NeuroImage* 2003; 19: 532–544.
- Friston KJ, Holmes AP, Worsley KJ, et al. Statistical parametric maps in functional imaging: A general linear approach. *Hum Brain Mapp* 1995; 2: 189–210.
- Friston KJ, Holmes A, Poline JB, et al. Detecting activations in PET and fMRI: Levels of inference and power. *NeuroImage* 1996; 4: 223–235.
- Fallon JH and Ziegler BT. The crossed cortico-caudate projection in the rhesus monkey. Neurosci Lett 1979; 15: 29–32.
- Dermon CR and Barbas H. Contralateral thalamic projections predominantly reach transitional cortices in the rhesus monkey. *J Comp Neurol* 1994; 344: 508–531.
- Alexander GE and Crutcher MD. Functional architecture of basal ganglia circuits: Neural substrates of parallel processing. *Trends Neurosci* 1990; 13: 266–271.
- Behrens TE, Johansen-Berg H, Woolrich MW, et al. Noninvasive mapping of connections between human thalamus and cortex using diffusion imaging. *Nat Neurosci* 2003; 6: 750–757.
- 30. Lieberman MD and Cunningham WA. Type I and type II error concerns in fMRI research: Re-balancing the scale. *Soc Cogn Affect Neurosci* 2009; 4: 423–428.
- Houtchens MK, Benedict RH, Killiany R, et al. Thalamic atrophy and cognition in multiple sclerosis. *Neurology* 2007; 69: 1213–1223.
- 32. Rocca MA, Mesaros S, Pagani E, et al. Thalamic damage and long-term progression of disability in multiple sclerosis. *Radiology* 2010; 257: 463–469.
- Calabrese M, Rocca MA, Atzori M, et al. A 3-year magnetic resonance imaging study of cortical lesions in relapse-onset multiple sclerosis. *Ann Neurol* 2010; 67: 376–383.