#### **ORIGINAL ARTICLE**



# **Thrombus Histology of Basilar Artery Occlusions**

#### Are There Differences to the Anterior Circulation?

M. Berndt<sup>1</sup>  $\bigcirc$  · H. Poppert<sup>2,7</sup> · K. Steiger<sup>3</sup> · J. Pelisek<sup>4,5</sup> · P. Oberdieck<sup>6</sup> · C. Maegerlein<sup>1</sup> · C. Zimmer<sup>1</sup> · S. Wunderlich<sup>7</sup> · B. Friedrich<sup>1</sup> · T. Boeckh-Behrens<sup>1</sup> · B. Ikenberg<sup>7</sup>

Received: 27 March 2020 / Accepted: 5 September 2020 © The Author(s) 2020

#### **Abstract**

**Background** For patients with acute vessel occlusions of the anterior circulation histopathology of retrieved cerebral thrombi has been reported to be associated to stroke etiology. Due to the relatively small incidence of posterior circulation stroke, exclusive histopathologic analyses are missing for this subgroup. The aim of the study was to investigate thrombus histology for patients with basilar artery occlusions and uncover differences to anterior circulation clots with respect to underlying etiology.

**Methods** A total of 59 basilar thrombi were collected during intracranial mechanical recanalization and quantitatively analyzed in terms of their relative fractions of the main constituents, e.g. fibrin/platelets (F/P), red (RBC) and white blood cells (WBC). Data were compared to histopathological analyses of 122 thrombi of the anterior circulation with respect to underlying pathogenesis.

**Results** The composition of basilar thrombi differed significantly to thrombi of the anterior circulation with an overall higher RBC amount (median fraction in % (interquartile range):0.48 (0.37–0.69) vs. 0.37 (0.28–0.50), p < 0.001) and lower F/P count (0.45 (0.21–0.58) vs. 0.57 (0.44–0.66), p < 0.001). Basilar thrombi composition did not differ between the different etiological stroke subgroups.

**Conclusion** The results depict a differing thrombus composition of basilar thrombi in comparison to anterior circulation clots with an overall higher amount of RBC. This may reflect different pathophysiologic processes between anterior and posterior circulation thrombogenesis, e.g. a larger proportion of appositional thrombus growth in the posterior circulation.

**Keywords** Stroke · Thrombectomy · Histology · Clot

The authors T. Boeckh-Behrens and B. Ikenberg contributed equally to the manuscript.

**Availability of data and material** The raw patient level data are available on reasonable request and after clearance by the local ethics committee.

**Data Sharing** The raw patient level data that support the findings of this study are available from the corresponding author on reasonable request and after clearance by the local ethics committee.

M. Berndt maria.berndt@tum.de

Published online: 02 October 2020

Department of Diagnostic and Interventional Neuroradiology, School of Medicine, Technical University of Munich, Munich, Germany

- <sup>2</sup> Helios Klinikum München West, Munich, Germany
- <sup>3</sup> Institute of Pathology, School of Medicine, Technical University of Munich, Munich, Germany
- Department of Vascular and Endovascular Surgery, Klinikum rechts der School of Medicine, Technical University of Munich, Munich, Germany
- Department of Vascular Surgery, University Hospital Zurich, Zurich, Switzerland
- Klinikum Neuperlach, Munich, Germany
- Department of Neurology, Klinikum rechts der Isar, School of Medicine, Technical University of Munich, Munich, Germany



#### **Abbreviations**

BAO Basilar artery occlusions

F/P Fibrin/platelets

LAA Large-artery atherosclerosis mRS Modified Rankin scale MT Mechanical thrombectomy

mTICI Modified thrombolysis in cerebral infarction NIHSS National Institutes of Health Stroke Scale

RBC Red blood cells
WBC White blood cells

# Introduction

Basilar artery occlusions (BAO) account for about 1% of all strokes. Importantly, they are associated with high mortality and morbidity rates without treatment [1–4]. As these rates can be reduced dramatically by mechanical thrombectomy (MT), MT is now standard care in most stroke centers [5–8] despite a lack of evidence by large randomized trials. Outcome rates seem to be comparable to those of large vessel occlusions of the anterior circulation [4, 9].

MT allows collection of thrombus material that can subsequently be used for histopathologic analysis. Due to their prevalent occurrence this has been applied in recent years predominantly for thrombi of the anterior circulation. With overall sample sizes of 20 to almost 200 thrombi, several single center studies included only up to 15 thrombi of the posterior circulation [10–15]. This small sample size may explain why no significant differences in thrombus composition were found between anterior and posterior circulation so far [10].

From a pathophysiological point of view it seems mandatory to study thrombi from patients with basilar artery occlusion (basilar thrombi) and those of the anterior circulation separately, as underlying pathogenesis with higher numbers of in situ thrombosis as well as flow conditions are different [16]. It seems plausible that these different conditions also influence thrombus evolution. Thrombus evolution directly affects thrombus composition, which in turn is influenced by local anatomical and flow conditions. Known associations between thrombus histology and underlying pathology or stroke etiology as well as angiographic and clinical outcome [10, 17] are probably not easy to apply to thrombi of the posterior circulation. Therefore, a dedicated histopathological analysis of vertebrobasilar thrombi is warranted.

Aim of the present study was to analyze a collective of basilar thrombi and compare their histopathologic composition to that of anterior circulation thrombi. Differences were further examined with respect to underlying etiology of stroke.



### **Material and Methods**

As primary end point, basilar thrombi were collected and analyzed in terms of their histopathologic composition. Existing data of a large collective of anterior circulation thrombi were used to compare their composition to basilar thrombi under consideration of the underlying stroke etiology. Clinical and angiographic data of patients with BAO were analyzed based on a prospectively collected database, and data were put into relation to thrombus composition.

The local ethics committee gave the project a positive vote under number 5518/12. If possible, informed consent of the patients was obtained. If patients were unable to decide concerning the informed consent, a waiver of consent was granted by the ethics committee.

#### **Study Population**

At our single comprehensive stroke center, we screened for patients with acute BAO, who were consecutively treated with second generation thrombectomy devices between 2008 and 2017 (n=134). Institutional eligibility criteria for mechanical thrombectomy in BAO as well as technical details of recanalization procedure can be found in [18]. In parts, clinical and neuroradiological parameters of this population were already described in [18]. Of this collective, 59 thrombi (44%) could be gathered and were available for further histological analysis.

The prospectively collected clinical and imaging data were retrospectively analyzed. Basic demographic, clinical, and interventional data of patients were gathered. The National Institutes of Health Stroke Scale (NIHSS) score was assessed by NIHSS-certified neurologists at time of admission and at time of discharge. The modified Rankin Scale (mRS) was used to assess disability at discharge. The modified thrombolysis in cerebral infarction (mTICI) score [19] was determined by two experienced neurointerventionalists in consensus.

Stroke pathogeneses were determined according to the international TOAST (Trial of ORG 10172 in Acute Stroke Treatment) classification [20] on the basis of diagnostic and clinical information available for each patient, including cerebral computed tomography (CT), CT angiography and magnetic resonance imaging, transcranial and extracranial duplex sonography, coagulation tests, long-term electrocardiography recording, and transthoracic or transesophageal echocardiography [21].

Concerning anterior circulation stroke, histological, etiological, clinical and angiographic data were taken from an existing database of 122 large vessel occlusions of the anterior circulation. In this study at the same single comprehensive stroke center in total 137 thrombi were analyzed, including 122 of the anterior circulation [10].

# **Histological Analysis of Thrombus Material**

All thrombi were processed as previously described [21]: thrombus material was immediately fixed in phosphatebuffered 10% formalin or 3.8% formaldehyde, transferred to 70% ethanol, and then embedded in paraffin. The formalin-fixed and paraffin-embedded thrombus material was cut into 2-um slices using a Microm HM 335 E microtome (Microm International GmbH, Walldorf, Germany), followed by hematoxylin-eosin staining of slices. The slides where digitalized at high resolution (0.252 µm per pixel, apparent magnification equivalent to 40× objective) with a Leica AT2 scanning system (Leica, Wetzlar, Germany) and saved as tif-files with Lempel-Ziv-Welch (LZW) compression. Histological analysis of thrombi was performed blinded to clinical and interventional data. The relative quantitative fraction of the different clot components, fibrin/platelets (F/P), red blood cells (RBCs), and white blood cells (WBCs) was evaluated using custom-made quantification software (CAMPThrombus 1.0, not commercially available) of the scanned slides of the complete retrieved thrombus material as reported before [22] (see Fig. 1). In the presence of multiple fragments, all fragments were included in the relative quantitative fraction analysis to ensure the entire clot is represented in the analysis.

Because the number of WBC inside the clots was low compared with the main components F/P and RBC [10], the respective amounts of these two components are approxi-

mately inversely proportional. It therefore seems reasonable to take the ratio of RBC/F/P (named composition ratio in the following) as an indicator of the overall clot composition.

#### **Statistical Analysis**

Quantitative histological data of thrombi were compared between the groups of anterior and posterior circulation as well as between etiological subgroups by means of nonparametric tests (Wilcoxon rank-sum tests).

*P*-values less than 5% were considered as statistically significant. All statistical analyses were performed using IBM SPSS Statistics (version 25, IBM Corp, Armonk, NY, USA).

## Results

#### **Patient Characteristics**

In total, thrombi from 59 patients with BAO were included in the study. Demographic, clinical and interventional data of patients are presented in Table 1. Histological composition of the basilar thrombi was compared to that of 122 large-vessel occlusions of the anterior circulation (anterior thrombi). Detailed description of this study cohort can be found in [10].

Fig. 1 Histopathologic morphology of two hematoxylin-eosin (HE) stained cerebral thrombi. a Thrombus retrieved from the middle cerebral artery. b thrombus from the basilar artery. Etiology of stroke of each was cardioembolic origin. Comparison of clot fractions depicts higher red blood cell count in the thrombus from posterior circulation. Both thrombi are HE-stained depicting red blood cells (red), white blood cell aggregations (dark blue) and fibrin/platelet area (purple). Black bar 150 μm in the overview image and  $50\,\mu m$ in the small box

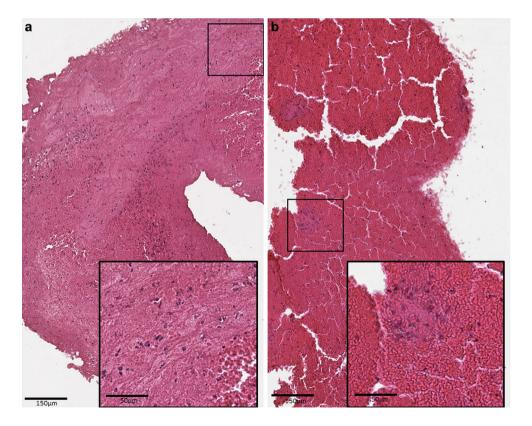



**Table 1** Patient characteristics. Baseline demographic, clinical and interventional data for all patients with acute basilar artery occlusion (BAO, n=59) and with large vessel occlusion of the anterior circulation (n=122). P-values of univariate analyses to test for a group difference (t-test for parametric variables, Wilcoxon rank-sum tests for non-parametric variables, Fisher's exact test for dichotomous categorical variables)

Characteristics	BAO (n = 59)	Large vessel occlusions of the anterior circulation $(n = 122)$	Univariate analyses group difference <i>p</i> -value
Age, years, median (IQR)	74 (59–81)	72 (60–80)	0.69
Sex, $n$ (%) (female)	19 (32%)	61 (50%)	0.03*
mTICI score post recanalization (n)	_	-	0.08
0–2a	1	13	_
2b	20	44	_
3	38	65	_
Recanalization time (min, median/IQR)	55 (35–85)	65.5 (28.5–107.3)	0.93
Preinterventional intravenous tPA (n)	23	79	0.001*
NIHSS (points, median/IQR)	_	_	_
Pretreatment	15 (9.25–22)	15 (11–18)	0.44
Posttreatment	5 (2-20.25)	6 (1–14)	0.10
mRS score posttreatment (n)	n = 44	n = 60	0.18
good clinical outcome <sup>a</sup>	15	23	_
bad clinical outcome <sup>b</sup>	29	37	_
TOAST	_	_	0.70
Large-artery atherosclerosis (TOAST 1)	11	21	_
Cardioembolic (TOAST 2)	28	58	_
Other determined etiology (TOAST 4)	7	11	_
Other undetermined etiology (TOAST 5)	13	32	_

mRS modified Rankin Scale, NIHSS National Institute of Health Stroke Scale, BAO basilar artery occlusion, mTICI modified thrombolysis in cerebral infarction, TOAST Trial of ORG 10172 in Acute Stroke Treatment, tPA tissue plasminogen activator

Asterisk n < 0.05

# Comparison of Thrombus Composition Between Anterior and Basilar Thrombi

The number of RBC in basilar thrombi (median fraction in % (IQR): 0.48 (0.37–0.69)) was significantly higher than that of anterior circulation thrombi (0.37 (0.28-0.50), p < 0.001). In contrast, BAO thrombi showed significantly lower F/P amount (fraction in %: 0.45 (0.21–0.58) vs. 0.57 (0.44–0.66) for the anterior circulation thrombi, p < 0.001). No significant differences were found for WBC components (fraction in %: 0.06 (0.04–0.08) in comparison to thrombi of the anterior circulation (0.05 (0.03-0.07), p = 0.11)). The composition ratio of the two main components (RBC and F/P) differed significantly between basilar (1.07 (0.63–3.14)) and anterior thrombi (0.67 (0.42-1.14), p < 0.001). An overview about relative compositions of basilar and anterior thrombi is shown in Fig. 2a–d.

Thrombus composition of basilar and anterior thrombi according to underlying stroke etiology is displayed in Fig. 2e-h. Corresponding values can be found in Table 2. In patients with LAA stroke (TOAST 1) thrombus composition did not statistically differ between the anterior and

posterior circulation (Table 2). For all other stroke subtypes, basilar thrombi showed significantly higher amounts of RBC and composition ratio and lower F/P-proportions than anterior thrombi (for statistical details see Table 2).

# Comparison of Thrombus Composition Between Stroke Subtypes Within Anterior and Basilar Thrombi

In patients with basilar artery occlusion, thrombus compositions showed similar RBC and F/P proportions for cardioembolic (TOAST 2) and cryptogenic (TOAST 5) stroke etiologies. Accordingly, values of the composition ratio did not differ significantly between these thrombi (p=0.64). Cardioembolic thrombi (TOAST 2) of the posterior circulation could not be differentiated from the thrombi caused by LAA (TOAST 1) in their composition ratio (p=0.94).

In anterior thrombi there was no statistical difference between TOAST 2 and 5 etiologies (p=0.61), but values of the composition ratio for cardioembolic thrombi (TOAST 2) compared to LAA thrombi (TOAST 1) were significantly lower (p=0.04).



<sup>&</sup>lt;sup>a</sup> mRS 0-3 for posterior and mRS 0-2 for anterior circulation

<sup>&</sup>lt;sup>b</sup> mRS > 3 for posterior and mRS > 2 for anterior circulation

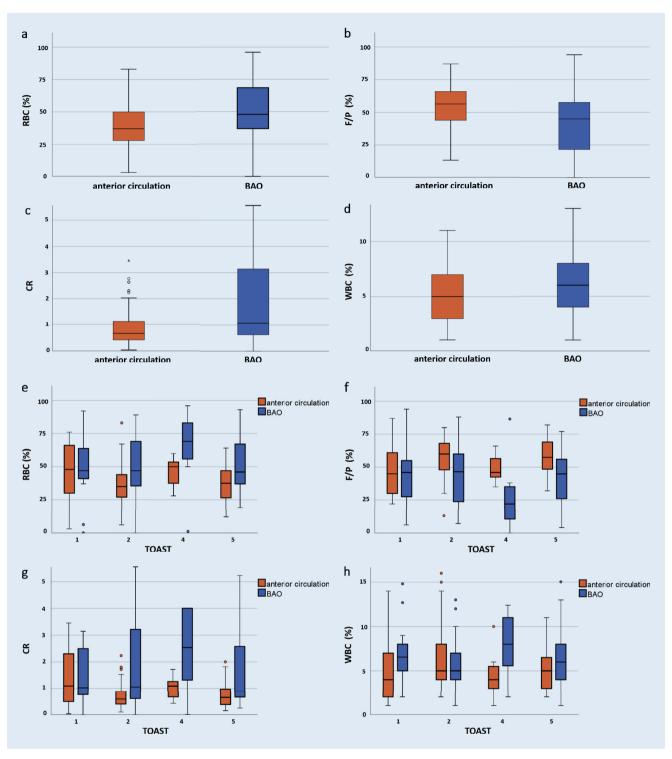

Fig. 2 a-d Distributions of thrombus compositions for thrombi of the anterior circulation in comparison to basilar thrombi (a RBC, b F/P, c CR, d WBC). e-h Thrombus composition according to stroke pathogeneses for anterior and basilar thrombi (e RBC, f F/P, g CR, h WBC) according to the TOAST classification (*I* large-artery atherosclerosis, 2 cardioembolic, 4 other determined etiology, 5 undetermined etiology). BAO basilar artery occlusion, RBC Red Blood Cells, WBC White Blood Cells, F/P Fibrin/Platelets, CR Composition Ratio (RBC/FP), TOAST Trial of ORG 10172 in Acute Stroke Treatment



**Table 2** Thrombus composition according to stroke etiology compared between anterior and posterior circulation thrombi. Compositions of thrombi (median fraction in %/IQR) for basilar artery occlusions (BAO, n = 59) and for large vessel occlusions of the anterior circulation (n = 122) in dependency of their stroke subtype. P-values of group comparisons (Wilcoxon rank-sum tests) are displayed

Stroke subtype		BAO n = 59	Thrombus components (median fraction in %/IQR)	LVOs of the anterior circulation $n = 122$	Thrombus components (median fraction in %/IQR)	Group comparison <i>p</i>
Large-artery atherosclerosis (TOAST 1)	RBC	11	0.47/0.37-0.92	21	0.48/0.30-0.72	0.87
	F/P		0.46/0.23-0.94		0.45/0.30-0.82	0.62
	CR		1.02/0.62-15.3		1.09/0.49-2.77	0.67
	WBC		0.07/0.04-0.15		0.04/0.02-0.10	0.16
Cardioembolic (TOAST 2)	RBC	28	0.47/0.36-0.89	57	0.35/0.27-0.63	$0.003^{*}$
	F/P		0.46/0.24-0.80		0.60/0.48-0.78	$0.009^{*}$
	CR		1.05/0.61-10.5		0.58/0.40-1.80	$0.004^{*}$
	WBC		0.05/0.04-0.12		0.05/0.04-0.19	0.44
Other determined etiology (TOAST 4)	RBC	7	0.69/0.50-0.96	11	0.50/0.37-0.60	$0.05^{*}$
	F/P		0.22/0.02-0.87		0.46/0.42-0.66	$0.02^{*}$
	CR		2.54/1.32-48		1.09/0.67-1.71	$0.04^{*}$
	WBC		0.08/0.05-0.12		0.04/0.03-0.10	$0.04^{*}$
Undetermined etiology (TOAST 5)	RBC	13	0.46/0.37-0.93	32	0.38/0.27-0.60	$0.04^{*}$
	F/P		0.45/0.26-0.77		0.58/0.49-0.74	$0.02^{*}$
	CR		0.89/0.66-23.3		0.65/0.38-1.82	$0.02^{*}$
	WBC		0.06/0.04-0.19		0.05/0.03-0.10	0.14

BAO basilar artery occlusion, LVO large vessel occlusion, TOAST Trial of ORG 10172 in Acute Stroke Treatment, RBC Red Blood Cells, WBC White Blood Cells, F/P Fibrin/Platelets, CR Composition Ratio (RBC/FP)

Asterisk p < 0.05

#### Discussion

In the present study, cerebral thrombi of patients with BAO were analyzed for thrombus composition. Clear differences were shown compared to thrombus composition of the anterior circulation: (A) basilar thrombi contained an overall higher fraction of RBCs. (B) Basilar thrombi did not have a specific pattern of thrombus composition for each stroke subtype (opposed to anterior thrombi). (C) All basilar thrombi had a similar thrombus composition to LAA thrombi (TOAST 1) of the anterior circulation. These findings are possibly based on different thrombus evolution processes in the posterior circulation with a higher proportion of appositional thrombus growth.

For the first time, to our knowledge, a collective of clots of the posterior circulation was analyzed concerning their histopathological thrombus composition. In the present study, 59 thrombi were gathered between 2008 and 2017. Although this number appears only moderate, this sample size exceeds all previously published histological analyses of occlusions within the posterior circulation by far, which is due to the lower frequency of BAO compared to occlusions in the anterior circulation [10–15].

Previous analyses with very low numbers of BAO occlusions found no significant differences between anterior and posterior circulation thrombi [10]. In our comparison of basilar and anterior thrombi, differences in histopathologi-

cal composition could be detected. Overall, basilar thrombi showed a higher RBC content. At first sight, it seems plausible that an overall higher RBC amount is due to a higher etiological proportion of LAA in the posterior compared to the anterior circulation, based on a higher number of in situ thromboses [4] or embolism from stenosis of the vertebral artery; however, the higher RBC amount was observed in all other etiological subgroups. Thus, the overall higher RBC amount in the BAO thrombi seems not to be driven by a relatively higher number of patients with LAA stroke but may have pathophysiological reasons.

In patients with LAA stroke, RBC proportions are similar between basilar and anterior thrombi. It seems reasonable that thrombi caused by LAA do not differ between the anterior and posterior circulation, as pathogenesis is similar. Thrombus formation is based on either embolism (e.g. due to a stenosis with ruptured plaque) or local thrombosis. This kind of thrombus evolution is characterized by an acute formation of thrombus, containing platelet aggregations and relatively high amounts of interspersed RBCs.

Most studies on anterior thrombi showed that RBC proportion is higher in thrombi caused by LAA, than in cardioembolic clots [10, 11]. This is different in basilar thrombi with a higher proportion of RBC for all underlying stroke causes, including cardioembolic strokes. This might be attributed to a different thrombus evolution process, as the posterior circulation is characterized by different flow



conditions compared to the anterior circulation [16, 18], probably causing a relevant amount of fresh appositional local thrombus with subsequently higher RBC amounts of the thrombi extracted from the posterior circulation.

Importantly, as it is known from experimental models, embolus trajectory may depend on thrombus size and density [23, 24]. The differing diameter of posterior circulation vessels could explain the overall difference of thrombus composition in these thrombi and should be considered in future analysis.

It is assumed that thrombus composition influences the efficacy of different thrombectomy techniques, improving the results of endovascular treatment [25]. The interventionalists could adapt their technique (e.g. utilization of aspiration) also dependent on the expected composition (besides different flow conditions [16]), as RBC thrombi tend to be softer and might be easier to extract with aspiration. The higher RBC count of basilar thrombi would reinforce the primary application of this technique in the vertebrobasilar system. Furthermore, future studies on larger numbers of clots from the posterior circulation could confirm previous studies on anterior circulation occlusions that showed that thrombus composition can be assessed by imaging parameters and could also give valuable information about pathogenesis [26, 27]. This would be valuable in the planning of the endovascular treatment.

Analysis of cerebral thrombi may support decision making concerning secondary prophylaxis after stroke in future [28]; however, as histological differentiation between stroke etiology does not work in basilar thrombi of our study population, our findings clearly show that results of studies focusing on anterior circulation stroke may be transferred to BAO stroke only carefully.

Our study has certain limitations. As thrombi could be gathered for about half of the entire BAO population only, a selection bias cannot be excluded, which affects all studies investigating retrieved thrombi. To evaluate this possible bias, we additionally performed a comparison between the group of patients with evaluable thrombi and the screened patients without analyzable clots regarding demographical, clinical and interventional variables (see supplementary material). This analysis showed no relevant differences in demographic and clinical parameters. There were no differences in the devices used for mechanical recanalization (stand-alone aspiration, stent-retriever only or mixed) and in reperfusion success (measured by mTICI), making a systematic bias unlikely. The longer recanalization time and higher total number of maneuvers within the group of patients without analyzable clots is caused by the outliers of hard clots or clots impossible to remove.

A further limitation is the method of histological analysis. We studied relative quantitative fractions of the different clot components only; however, the clot structure itself

was not investigated. To differentiate the parts of appositional thrombus growth with an assumed dominant RBC amount this approach would be helpful and should be applied in further studies. Finally, although TOAST classification was originally designed independently of vascular territory [29], we could not exclude the possibility that the posterior vascular territory affected diagnosis and work-up of stroke etiology in our patients. This, in turn would affect the comparison between subgroups.

#### Conclusion

Evidence for a differing thrombus composite was shown between anterior and posterior circulation with an overall higher RBC amount in basilar thrombi. This is possibly based on a different thrombus evolution process in the posterior circulation with a higher proportion of appositional thrombus growth. Results of studies with anterior thrombi, especially regarding the evaluation of secondary prophylaxis strategies, may be transferred to BAO stroke only carefully.

**Funding** This research received no specific grant from any funding agency in the public, commercial or not-for-profit sectors.

**Author Contribution** Substantial contributions to the conception or design of the work T. Boeckh-Behrens, H. Poppert, B. Ikenberg, M. Berndt; and to the acquisition and analysis: **ALL**.

Drafting the work T. Boeckh-Behrens; B. Ikenberg, M. Berndt or revising it critically for important intellectual content: **ALL**.

Final approval of the version to be published: ALL.

Agreement to be accountable for all aspects of the work in ensuring that questions related to the accuracy or integrity of any part of the work are appropriately investigated and resolved: **ALL**.

Funding Open Access funding enabled and organized by Projekt DEAL.

#### Compliance with ethical guidelines

Conflict of interest M. Berndt, H. Poppert, K. Steiger, J. Pelisek, P. Oberdieck, C. Maegerlein, C. Zimmer, S. Wunderlich, B. Friedrich, T. Boeckh-Behrens and B. Ikenberg declare that they have no competing interests.

**Ethical standards** The local ethics committee gave the project a positive vote under number 5518/12.

**Open Access** This article is licensed under a Creative Commons Attribution 4.0 International License, which permits use, sharing, adaptation, distribution and reproduction in any medium or format, as long as you give appropriate credit to the original author(s) and the source, provide a link to the Creative Commons licence, and indicate if changes were made. The images or other third party material in this article are included in the article's Creative Commons licence, unless indicated otherwise in a credit line to the material. If material is not included in the article's Creative Commons licence and your intended use is not permitted by statutory regulation or exceeds the permitted use, you will need to obtain permission directly from the copyright holder. To view



a copy of this licence, visit http://creativecommons.org/licenses/by/4. 0/.

#### References

- Mattle HP, Arnold M, Lindsberg PJ, Schonewille WJ, Schroth G. Basilar artery occlusion. Lancet Neurol. 2011;10:1002–14.
- Smith WS. Intra-arterial thrombolytic therapy for acute basilar occlusion: pro. Stroke. 2007;38(2 Suppl):701–3.
- Zeng Q, Tao W, Lei C, Dong W, Liu M. Etiology and Risk Factors of Posterior Circulation Infarction Compared with Anterior Circulation Infarction. J Stroke Cerebrovasc Dis. 2015;24:1614–20.
- 4. Meinel TR, Kaesmacher J, Chaloulos-Iakovidis P, Panos L, Mordasini P, Mosimann PJ, Michel P, Hajdu S, Ribo M, Requena M, Maegerlein C, Friedrich B, Costalat V, Benali A, Pierot L, Gawlitza M, Schaafsma J, Pereira VM, Gralla J, Fischer U. Mechanical thrombectomy for basilar artery occlusion: efficacy, outcomes, and futile recanalization in comparison with the anterior circulation. J Neurointery Surg. 2019;11:1174–80.
- Sheng K, Tong M. Therapy for acute basilar artery occlusion: a systematic review and meta-analysis. F1000Res. 2019;8:165.
- 6. Guillaume M, Lapergue B, Gory B, Labreuche J, Consoli A, Mione G, Humbertjean L, Lacour JC, Mazighi M, Piotin M, Blanc R, Richard S; Endovascular Treatment in Ischemic Stroke (ETIS) Investigators. Rapid Successful Reperfusion of Basilar Artery Occlusion Strokes With Pretreatment Diffusion-Weighted Imaging Posterior-Circulation ASPECTS <8 Is Associated With Good Outcome. J Am Heart Assoc. 2019;8:e010962.</p>
- Kaneko J, Ota T, Tagami T, Unemoto K, Shigeta K, Amano T, Ueda M, Matsumaru Y, Shiokawa Y, Hirano T; TREAT Study Group. Endovascular treatment of acute basilar artery occlusion: Tama-REgistry of Acute Thrombectomy (TREAT) study. J Neurol Sci. 2019;401:29–33.
- Shu L, Salehi Ravesh M, Jansen O, Jensen-Kondering U. Stent Retriever Thrombectomy Potentially Increases the Recanalization Rate, Improves Clinical Outcome, and Decreases Mortality in Acute Basilar Occlusion: A Systematic Review and Meta-Analysis. Cerebrovasc Dis Extra. 2019;9:46–56.
- 9. Wollenweber FA, Tiedt S, Alegiani A, Alber B, Bangard C, Berrouschot J, Bode FJ, Boeckh-Behrens T, Bohner G, Bormann A, Braun M, Dorn F, Eckert B, Flottmann F, Hamann GF, Henn KH, Herzberg M, Kastrup A, Kellert L, Kraemer C, Krause L, Lehm M, Liman J, Lowens S, Mpotsaris A, Papanagiotou P, Petersen M, Petzold GC, Pfeilschifter W, Psychogios MN, Reich A, von Rennenberg R, Röther J, Schäfer JH, Siebert E, Siedow A, Solymosi L, Thonke S, Wagner M, Wunderlich S, Zweynert S, Nolte CH, Gerloff C, Thomalla G, Dichgans M, Fiehler J. Functional Outcome Following Stroke Thrombectomy in Clinical Practice. Stroke. 2019;50:2500–6.
- Boeckh-Behrens T, Kleine JF, Zimmer C, Neff F, Scheipl F, Pelisek J, Schirmer L, Nguyen K, Karatas D, Poppert H. Thrombus Histology Suggests Cardioembolic Cause in Cryptogenic Stroke. Stroke. 2016;47:1864–71.
- 11. Sporns PB, Hanning U, Schwindt W, Velasco A, Minnerup J, Zoubi T, Heindel W, Jeibmann A, Niederstadt TU. Ischemic Stroke: What Does the Histological Composition Tell Us About the Origin of the Thrombus? Stroke. 2017;48:2206–10.
- 12. Niesten JM, van der Schaaf IC, van Dam L, Vink A, Vos JA, Schonewille WJ, de Bruin PC, Mali WP, Velthuis BK. Histopathologic composition of cerebral thrombi of acute stroke patients is correlated with stroke subtype and thrombus attenuation. PLoS One. 2014;9:e88882.
- 13. Hashimoto T, Hayakawa M, Funatsu N, Yamagami H, Satow T, Takahashi JC, Nagatsuka K, Ishibashi-Ueda H, Kira JI, Toyoda K. Histopathologic Analysis of Retrieved Thrombi Associated With

- Successful Reperfusion After Acute Stroke Thrombectomy. Stroke. 2016:47:3035–7
- Simons N, Mitchell P, Dowling R, Gonzales M, Yan B. Thrombus composition in acute ischemic stroke: a histopathological study of thrombus extracted by endovascular retrieval. J Neuroradiol. 2015;42:86–92.
- 15. Marder VJ, Chute DJ, Starkman S, Abolian AM, Kidwell C, Liebeskind D, Ovbiagele B, Vinuela F, Duckwiler G, Jahan R, Vespa PM, Selco S, Rajajee V, Kim D, Sanossian N, Saver JL. Analysis of thrombi retrieved from cerebral arteries of patients with acute ischemic stroke. Stroke. 2006;37:2086–93.
- Lindsberg PJ, Pekkola J, Strbian D, Sairanen T, Mattle HP, Schroth G. Time window for recanalization in basilar artery occlusion: Speculative synthesis. Neurology. 2015;85:1806–15.
- 17. Sporns PB, Jeibmann A, Minnerup J, Broocks G, Nawabi J, Schön G, Fiehler J, Wildgruber M, Heindel W, Kemmling A, Hanning U. Histological Clot Composition Is Associated With Preinterventional Clot Migration in Acute Stroke Patients. Stroke. 2019;50:2065–71.
- Boeckh-Behrens T, Pree D, Lummel N, Friedrich B, Maegerlein C, Kreiser K, Kirschke J, Berndt M, Lehm M, Wunderlich S, Mosimann PJ, Fischer U, Zimmer C, Kaesmacher J. Vertebral Artery Patency and Thrombectomy in Basilar Artery Occlusions. Stroke. 2019;50:389–95.
- 19. Zaidat OO, Yoo AJ, Khatri P, Tomsick TA, von Kummer R, Saver JL, Marks MP, Prabhakaran S, Kallmes DF, Fitzsimmons BF, Mocco J, Wardlaw JM, Barnwell SL, Jovin TG, Linfante I, Siddiqui AH, Alexander MJ, Hirsch JA, Wintermark M, Albers G, Woo HH, Heck DV, Lev M, Aviv R, Hacke W, Warach S, Broderick J, Derdeyn CP, Furlan A, Nogueira RG, Yavagal DR, Goyal M, Demchuk AM, Bendszus M, Liebeskind DS; Cerebral Angiographic Revascularization Grading (CARG) Collaborators; STIR Revascularization working group; STIR Thrombolysis in Cerebral Infarction (TICI) Task Force. Recommendations on angiographic revascularization grading standards for acute ischemic stroke: a consensus statement. Stroke. 2013;44:2650–63.
- Adams HP Jr, Bendixen BH, Kappelle LJ, Biller J, Love BB, Gordon DL, Marsh EE 3rd. Classification of subtype of acute ischemic stroke. Definitions for use in a multicenter clinical trial. TOAST. Trial of Org 10172 in Acute Stroke Treatment. Stroke. 1993;24:35–41.
- Boeckh-Behrens T, Schubert M, Förschler A, Prothmann S, Kreiser K, Zimmer C, Riegger J, Bauer J, Neff F, Kehl V, Pelisek J, Schirmer L, Mehr M, Poppert H. The Impact of Histological Clot Composition in Embolic Stroke. Clin Neuroradiol. 2016;26:189–97.
- Berndt M, Prothmann S, Maegerlein C, Oberdieck P, Zimmer C, Hegge B, Pelisek J, Schirmer L, Poppert H, Boeckh-Behrens T. Artificial Stroke Clots: How Wide is the Gap to the Real World? World Neurosurg. 2018;110:e90–9.
- Bushi D, Grad Y, Einav S, Yodfat O, Nishri B, Tanne D. Hemodynamic evaluation of embolic trajectory in an arterial bifurcation: an in-vitro experimental model. Stroke. 2005;36:2696–700.
- 24. Chung EM, Hague JP, Chanrion MA, Ramnarine KV, Katsogridakis E, Evans DH. Embolus trajectory through a physical replica of the major cerebral arteries. Stroke. 2010;41:647–52.
- Madjidyar J, Pineda Vidal L, Larsen N, Jansen O. Influence of Thrombus Composition on Thrombectomy: ADAPT vs. Balloon Guide Catheter and Stent Retriever in a Flow Model. Rofo. 2020;192:257–63.
- 26. Berndt MT, Pree D, Kaesmacher J, Maegerlein C, Friedrich B, Zimmer C, Wunderlich S, Mück FG, Wirth S, Boeckh-Behrens T. From Perviousness to Plaque Imaging in Acute Basilar Occlusions: The Impact of Underlying Stenosis and How to Detect It. Stroke. 2020;51:766–74.



- 27. Berndt M, Friedrich B, Maegerlein C, Moench S, Hedderich D, Lehm M, Zimmer C, Straeter A, Poppert H, Wunderlich S, Schirmer L, Oberdieck P, Kaesmacher J, Boeckh-Behrens T. Thrombus Permeability in Admission Computed Tomographic Imaging Indicates Stroke Pathogenesis Based on Thrombus Histology. Stroke. 2018;49:2674–82.
- Bacigaluppi M, Semerano A, Gullotta GS, Strambo D. Insights from thrombi retrieved in stroke due to large vessel occlusion. J Cereb Blood Flow Metab. 2019;39:1433–51.
- 29. Chung JW, Park SH, Kim N, Kim WJ, Park JH, Ko Y, Yang MH, Jang MS, Han MK, Jung C, Kim JH, Oh CW, Bae HJ. Trial of ORG 10172 in Acute Stroke Treatment (TOAST) classification and vascular territory of ischemic stroke lesions diagnosed by diffusion-weighted imaging. J Am Heart Assoc. 2014;3:e001119.

