



Ischemic Stroke of Suspected Cardioembolic Origin Despite Anticoagulation: Does Thrombus Analysis Help to Clarify Etiology?

Benno Ikenberg^{1*}, Tobias Boeckh-Behrens², Christian Maegerlein², Johanna Härtl¹, Moritz Hernandez Petzsche², Claus Zimmer², Silke Wunderlich¹ and Maria Berndt²

¹ Department of Neurology, School of Medicine, Klinikum rechts der Isar, Technical University of Munich, Munich, Germany, ² Department of Diagnostic and Interventional Neuroradiology, School of Medicine, Klinikum rechts der Isar, Technical University of Munich, Munich, Germany

OPEN ACCESS

Edited by:

Karen Doyle, National University of Ireland Galway, Ireland

Reviewed by:

Davide Strambo, Centre Hospitalier Universitaire Vaudois (CHUV), Switzerland Marialuisa Zedde, IRCCS Local Health Authority of Reggio Emilia, Italy

> *Correspondence: Benno lkenberg benno.ikenberg@tum.de

Specialty section:

This article was submitted to Stroke, a section of the journal Frontiers in Neurology

Received: 29 November 2021 Accepted: 25 January 2022 Published: 11 March 2022

Citation:

Ikenberg B, Boeckh-Behrens T, Maegerlein C, Härtl J, Hernandez Petzsche M, Zimmer C, Wunderlich S and Berndt M (2022) Ischemic Stroke of Suspected Cardioembolic Origin Despite Anticoagulation: Does Thrombus Analysis Help to Clarify Etiology? Front. Neurol. 13:824792. doi: 10.3389/fneur.2022.824792 **Introduction:** Despite sufficient oral anticoagulation (OAC) to prevent cardioembolism, some patients suffer from cerebral ischemic strokes of suspected cardioembolic origin. Reasons for that are not clarified yet. In certain cases, the suspected cardioembolic origin of stroke is questioned. This study aimed to understand the thrombi origin and pathophysiology in patients suffering from stroke despite OAC by the analysis of histologic thrombus composition and imaging characteristics.

Materials and Methods: On two distinct cohorts, we retrospectively analyzed histologic (n = 92) and imaging features (n = 64), i.e., thrombus perviousness in admission CT imaging, of cerebral thrombi retrieved by the endovascular treatment for a large vessel occlusion of the anterior circulation. In each group, patients with non-cardioembolic strokes and suspected cardioembolic strokes with or without anticoagulation were compared.

Results: Fibrin/platelet content of suspected cardioembolic thrombi (mean/SD 57.2% ± 13) is higher than in non-cardioembolic thrombi (48.9% ± 17; p = 0.01). In suspected cardioembolic thrombi, the fibrin/platelet content does not differ in the subgroups of patients with (57.3% ± 13) and without prior OAC treatment (56.6% ±13; p = 0.8), both with higher values than non-cardioembolic thrombi. Thrombus perviousness (ϵ) of suspected cardioembolic thrombi (0.02 ± 0.02; p < 0.001). Further, ϵ is higher in suspected cardioembolic thrombi with OAC than in cardioembolic thrombi without OAC (0.06 ± 0.03; p = 0.04) and with insufficient OAC (0.04 ± 0.02; p = 0.07).

Conclusion: Thrombi of the suspected cardioembolic origin of patients with prior OAC do not differ in their histologic composition from those without prior OAC, but both differ from non-cardioembolic thrombi. These histologic results make a non-cardioembolic etiology for strokes despite prior OAC rather unlikely but favor other reasons for these ischemic events. Perviousness assessment reinforces the histologic findings, with

1

additional information about the OAC thrombi, which present with higher perviousness. This suggests that OAC would not affect the relative histologic thrombus composition but may alter the microstructure, as reflected by perviousness.

Keywords: thrombus, stroke, anticoagulation, histology, perviousness, cardioembolism, thrombectomy

INTRODUCTION

Cerebral ischemic stroke due to a large vessel occlusion is often caused by cardioembolism. For prophylaxis of patients with cardioembolic stroke, mostly receive oral anticoagulation (OAC) (1–3). However, despite sufficient medication, some patients suffer from cerebral ischemic strokes of the suspected cardioembolic origin (4). These patients are at higher risk for further stroke recurrence (4, 5), which illustrates the importance of a better pathophysiologic understanding of these ischemic events despite therapy, as reasons for that are not clarified yet. Phenomena, such as non-adherence to medication, genetic predisposition regarding drug effectiveness, or lastly another underlying stroke cause than the suspected cardioembolic origin have been discussed (4, 6, 7). So far, selection of an appropriate secondary prophylaxis to prevent the stroke recurrence in such patients remains difficult for the attending stroke physicians.

Etiologic stroke work-up includes, among others, Holtermonitoring, laboratory analysis, ultrasound of the brain supplying blood vessels, and echocardiography (2). In addition to this routine work-up, the histologic analysis of cerebral thrombi is now widely available and may be helpful to determine the underlying stroke cause (8, 9). Furthermore, an imaging analysis of thrombus characteristics (such as, thrombus perviousness measurement) may be helpful to determine the underlying stroke cause or optimize recanalization procedure (10-12).

With regard to an increased risk of stroke recurrence after an ischemic event despite anticoagulation for a suspected cardioembolic source (4, 5), the important question remains which is the appropriate secondary prophylaxis for those patients. In the present study, the histologic and imaging characteristics of thrombi from patients with an acute ischemic stroke despite anticoagulation for treatment of a suspected cardioembolic source were analyzed and compared with suspected cardioembolic strokes without anticoagulation as well as patients with non-cardioembolic stroke. This study aimed to evaluate the underlying pathophysiologic background of ischemic strokes despite anticoagulation and address the question of suspected differing etiology that is not clarified yet.

MATERIALS AND METHODS

In a first step, the histologic thrombus composition of an existing collection of anterior circulation thrombi was analyzed depending on prior anticoagulation and with respect to the determined underlying stroke etiology.

In a second step, imaging thrombus characteristics of an independent cohort were compared depending on prior

anticoagulation and with respect to the determined underlying stroke etiology.

The local ethics committee gave a positive vote to analyze histologic (5518/12) and imaging (250/178) thrombus characteristics. For patients with the histologic analysis, informed consent of the patients was obtained. Need for informed patient consent for retrospective imaging analysis was waived in accordance with the ethical standards of the 1964 Declaration of Helsinki and its later amendments.

Sample and Patient Description

The histologic cohort (n = 122) consisted of patients with a large vessel occlusion of the anterior circulation who were treated at a single comprehensive stroke center between October 2010 and September 2012 and whose thrombi were collected during the endovascular treatment therapy [cohort already described in Boeckh-Behrens et al. (13)].

The independent imaging cohort (n = 101) consisted of a homogenous collective of patients with an acute occlusion of the middle cerebral artery, treated at the same single comprehensive stroke center between January 2015 and December 2017 after applying specified exclusion criteria as described in a previous work (11).

In each cohort, patients with a determined cause of stroke were identified [Trial of ORG 10172 in Acute Stroke Treatment (TOAST) group 1, 2, and 4 (14)] and categorized as suspected cardioembolic or non-cardioembolic. TOAST group 1 (large-artery atherosclerosis) and 4 (stroke of other determined etiology) were categorized as non-cardioembolic. TOAST group 2 (cardioembolism) was categorized as cardioembolic. Patients with an undetermined cause of stroke (TOAST 5), which includes patients with more than one possible stroke etiology, were excluded from the analysis. Imaging and histologic characteristics of thrombi of suspected cardioembolic origin were analyzed in respect of prior anticoagulation and compared with non-cardioembolic thrombi without anticoagulation. Thrombi with insufficient anticoagulation were analyzed separately.

The prospectively collected clinical, imaging, and histologic data were retrospectively analyzed and partly described before (11, 13). Basic demographic, clinical, and interventional data of patients were gathered. The National Institutes of Health Stroke Scale (NIHSS) score was assessed by NIHSS-certified neurologists at the time of admission and at time of discharge. The modified thrombolysis in cerebral infarction (mTICI)–score (15) was determined by two experienced neuro-interventionalists in consensus. All patient charts were reviewed for the presence (OAC+) or absence (OAC-) of prior anticoagulation. Sufficient anticoagulation was defined as drug intake according to the recommended prescription. Insufficient anticoagulation was defined as an intake of direct anticoagulation in a lower dose than

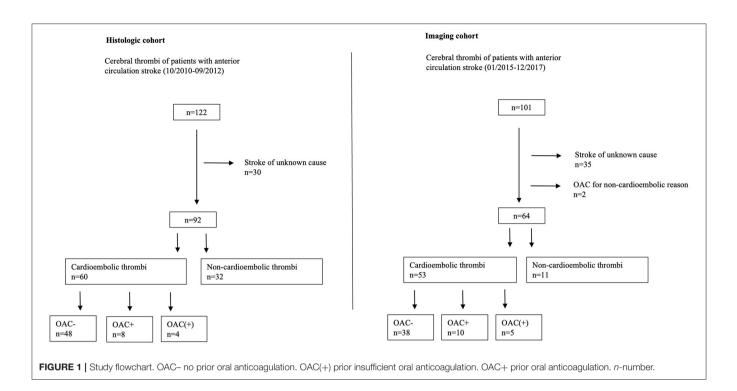

formally required by prescription rules and delayed intake but latest within 48 h or with an international normalized ratio in a therapeutic range of 1.5–1.9 for vitamin-K-antagonists.

Stroke pathogeneses were determined according to the international TOAST classification (14) based on work-up of stroke etiology which includes Holter-monitoring, laboratory analysis, an ultrasound of the brain supplying blood vessels, and a cardiac echocardiography among others (2).

Histologic Analysis of Cerebral Thrombi

Within the histologic cohort, a quantitative analysis of the main components count was performed. Therefore, formalin-fixed and paraffin-embedded thrombi were sectioned in 2- μ m-thick slides followed by the H&E staining and high-resolution scanning of the slides as previously described (16). Based on the color-guided segmentation, a quantitative analysis of the main components (fibrin/platelet, red blood cell, and white blood cell as fractions in percentage) was done using custom-made quantification software (CAMPThrombus 1.0), which has been previously explained in more detail (17). In the case of thrombus fragmentation, all fragments were included in the histologic analysis.

Thrombus Perviousness Assessment

Within the perviousness cohort, the thrombus perviousness parameter void fraction ϵ was assessed for each patient in admission CT imaging as described in Berndt et al. (11). In a first step, change in thrombus attenuation Δt was measured by the increase of Hounsfield units (HU) between the native CT (native clot density) and CTA scan after automatic alignment using rigid registration method. The value of ϵ was calculated as the ratio of Δt within the thrombus and in the contralateral artery.

Statistical Analysis

Quantitative histologic data of thrombi were compared between the groups with and without anticoagulation as well as between etiologic subgroups by means of nonparametric tests (Wilcoxon rank-sum tests) or Student's *t*-test, according to required test criteria. Baseline data were compared with Student's *t*-test or exact Fisher's test for categorical variables. The values of *p* less than 5% were considered as statistically significant. All statistical analyses were performed using the IBM SPSS Statistics (version 26, IBM Corp, Armonk, NY).

RESULTS

Baseline Characteristics

In total, 92 patients were identified appropriate for the analysis of thrombus histology (histologic cohort) and 64 patients for the assessment of cerebral thrombus perviousness (imaging cohort). Patient numbers and reasons for the exclusion in both cohorts are summarized in the study flowchart presented in **Figure 1**. Clinical baseline characteristics of thrombi of a suspected cardioembolic origin are displayed in **Table 1** for the histologic and imaging cohort, each according to the presence or absence of prior OAC. Baseline data of all thrombi without stratification for prior anticoagulation were presented before (11, 13).

Histologic Thrombus Characteristics—Impact of Etiology and Prior OAC

Compared with non-cardioembolic thrombi (n = 32; mean/SD 48.9% \pm 17), suspected cardioembolic thrombi (n = 60) present with a higher fibrin/platelet content (57.2% \pm 13; p = 0.01;

	Histologic cohort		p-value	Imaging cohort		p-value
	OAC- (n = 48)	OAC+ (n = 8)		OAC- (n = 38)	OAC+ (<i>n</i> = 10)	
Age in years (median, IQR)	78 (72.25–85)	77 (71.25–83.75)	0.9	79 (73.75–86.25)	85 (79.25–88.5)	0.1
Sex, female n (%)	35 (72.9)	2 (25)	<0.05	19 (50)	6 (60)	0.7
TICI Score >2b n (%)	40 (83.3)	7 (87.5)	0.6	32 (84.2)	9 (90)	0.6
Bridging thrombolysis n (%)	40 (83.3)	0 (0)	<0.05	15 (39.75)	0 (O)	<0.05
NIHSS at admission (median, IQR)	16 (11–18)	19 (12–24)	0.2	15 (9–17.25)	17 (13.5–20)	0.2
NIHSS at discharge (median, IQR)	8 (2–16)	6 (2–12)	0.4	4.5 (0-12)	11 (5.75-14.5)	0.2
Type of prior anticoagulat	ion					
-DOAC	O (O)	5 (62.5)	<0.05	O (O)	9 (90)	< 0.05
–VKA	O (O)	3 (37.5)	< 0.05	O (O)	1 (10)	< 0.05

TABLE 1 | Baseline characteristics of patients with suspected cardioembolic stroke in respect of prior anticoagulation for the histologic and imaging cohort.

DOAC, direct oral anticoagulation; INR, international normalized ratio; IQR, interquartile range; NIHSS, National Institutes of Health Stroke Scale; n, number; OAC+, prior oral anticoagulation intake; OAC-, no prior oral anticoagulation; TICI, thrombolysis in cerebral infarction; VKA, vitamin K antagonist.

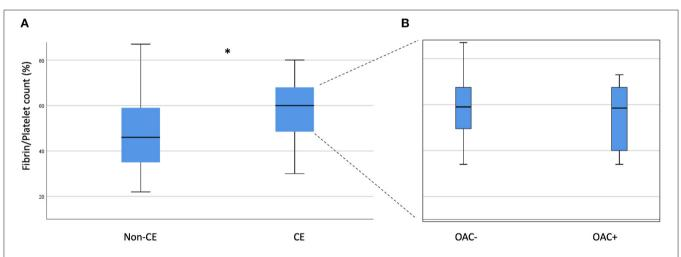

FIGURE 2 | Thrombus histology of non-cardioembolic and suspected cardioembolic thrombi with focus to prior anticoagulation. (A) Comparison of non-cardioembolic (Non-CE) and suspected cardioembolic (CE) thrombi. (B) Among cardioembolic thrombi comparison of thrombi without (OAC-) and with (OAC+) prior anticoagulation. No statistical significant difference was observed. * indicates p < 0.05.

Figure 2A). For the subgroup of OAC– thrombi, this difference reached a statistic level of significance (n = 48; 56.6% \pm 13; p = 0.02), while in OAC+ thrombi, the higher fibrin/platelet count compared with non-cardioembolic thrombi was non-significant different (n = 8; 57.3% \pm 13; p = 0.1).

Fibrin/platelet content of suspected cardioembolic OACthrombi (56.6% \pm 13) did not differ from OAC+ thrombi (57.3% \pm 13; p = 0.8; **Figure 2B**).

Red blood cell count (35.8% \pm 15 vs. 37.3% \pm 15; p = 0.9) and white blood cell count (7.4% \pm 6 vs. 5.5% \pm 4; p = 0.2) did not differ between OAC– and OAC+ thrombi of suspected cardioembolic origin.

Imaging Characteristics of Cerebral Thrombi—Impact of Etiology and Prior OAC

Compared with non-cardioembolic thrombi (n = 11; mean/SD 0.02 \pm 0.02), suspected cardioembolic thrombi (n = 53) present with a higher thrombus perviousness (ε) (0.06 \pm 0.04; p < 0.001; **Figure 3A**). Thrombus perviousness of OAC+ suspected cardioembolic thrombi (n = 10; 0.09 \pm 0.06) is significantly higher than in non-cardioembolic thrombi (0.02 ± 0.02 ; p < 0.001).

In thrombi of suspected cardioembolic origin with anticoagulation, thrombus perviousness is significantly higher

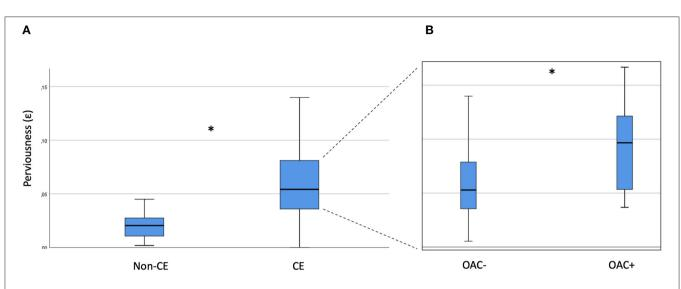

FIGURE 3 | Thrombus perviousness of non-cardioembolic and suspected cardioembolic thrombi with focus to prior anticoagulation. (A) Comparison of non-cardioembolic (Non-CE) and suspected cardioembolic (CE) thrombi. (B) Among cardioembolic thrombi comparison of thrombi without (OAC-) and with (OAC+) prior anticoagulation. * indicates p < 0.05.

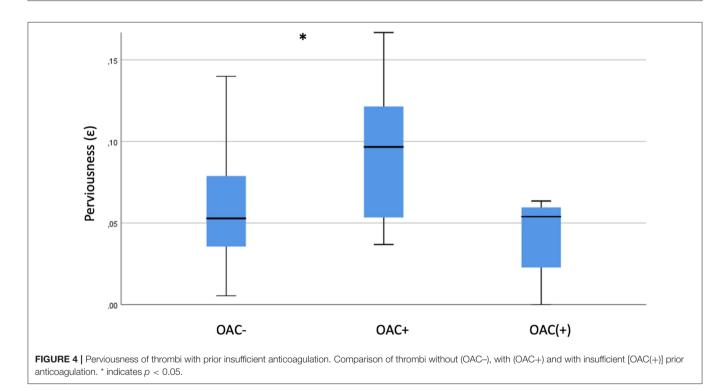

 (0.09 ± 0.06) than in thrombi without anticoagulation (n = 38; 0.06 ± 0.03 ; p = 0.04; as shown in **Figure 3B**).

The other imaging characteristics (change in thrombus attenuation Δt and native clot density) were higher for OAC+ thrombi (Δt : 17.2 \pm 7 HU/clot density: 59.8 \pm 45 HU) than for OAC- thrombi (Δt : 14.5 \pm 10 HU; p = 0.2/clot density: 43.2 \pm 10 HU; p = 0.4), but without statistic level of significance.

Characteristics of Thrombi With Insufficient OAC

Thrombus perviousness (ε) in thrombi with insufficient anticoagulation (n = 5; 0.04 \pm 0.02) was similar to thrombi without anticoagulation (0.06 \pm 0.03; p = 0.4), but lower compared with thrombi with full anticoagulation (0.09 \pm 0.06; p = 0.07; as shown in **Figure 4**). Fibrin/platelet content of thrombi with insufficient anticoagulation (n = 4; 63.5% \pm 14) did not

differ to other thrombi with (57.3% \pm 13; p = 0.6) or without (56.6% \pm 14; p = 0.3) anticoagulation.

DISCUSSION

The present study investigates thrombus characteristics of suspected cardioembolic thrombi with respect to prior anticoagulation. The main findings are the following:

- (i) Cerebral thrombi of patients with anticoagulation for a suspected cardioembolic source had the same histologic composition as thrombi without anticoagulation, but both differ from non-cardioembolic thrombi.
- (ii) Thrombus perviousness was increased in thrombi of suspected cardioembolic origin in case of prior anticoagulation. Additionally, anticoagulation might have a dose dependent effect on thrombus perviousness.

This means that the overall composition of the key clot components would not be altered by anticoagulation. At first sight, this seems to be in contrast to the clear differences regarding the perviousness as an association between histology and perviousness is known. However, the differing perviousness in case of prior anticoagulation may just reflect an alteration of the thrombi on the microstructural level regarding clot or fibrin—tissue.

Thrombi of patients with a suspected cardioembolic stroke treated with anticoagulation were not similar to noncardioembolic thrombi in their histologic composition. Based on this histologic analysis, the theory that cerebral ischemic strokes in patients with prior anticoagulation to prevent cardioembolism are caused by another but so far undetected embolic source is not supported. Other causes for stroke occurrence despite anticoagulation in these patients may be discussed, such as non-adherence to medication or genetic predisposition (4, 6, 7). Though appropriate secondary prophylaxis remains challenging in patients with an ischemic stroke despite prior anticoagulation, this histologic finding seems to reassure common clinical practice to continue anticoagulation without further evidence to add a second drug class, such as a platelet inhibitor, which is primary indicated in stroke of arterioembolic origin.

To our knowledge, this is the first study investigating the effect of anticoagulation on cerebral thrombus composition. One previous study reported subgroups depending on prior anticoagulation (18), with a higher fibrin count in patients with anticoagulation, however, the results are based on a smaller sample size and show a remarkable high fibrin count. The meaning of that finding was not interpreted further but reported in a subgroup only.

According to the presented data, thrombus perviousness as an imaging-based parameter of thrombus characteristics is increased in patients with prior anticoagulation. This finding is in line with *ex vivo* studies, which showed that anticoagulation alters clot permeability (19–22). In the present study, histologic analysis showed that overall clot composition is not altered, however, perviousness is increased in the case of prior anticoagulation. This could be explained by an effect of anticoagulation on the microstructure of clots, especially on the fibrin tissue. It can be suspected that a solution of fibrin bridges by anticoagulation would result in an increased perviousness of the clots.

So far, no study particularly investigated that question for cerebral thrombi of patients receiving anticoagulation based on imaging parameters *in vivo*. Only Kufner et al. reported a subgroup of patients with prior anticoagulation with no observable impact of anticoagulation on thrombus perviousness irrespective of stroke etiology (12). However, the analysis did not focus on stroke etiology and cardioembolic thrombi. This could mask the observed effect of anticoagulation on perviousness, as thrombus origin is known to have a main impact on thrombus characteristics (11, 12).

The fact that perviousness tends to be lower in patients with insufficient anticoagulation underlines the results and raises the possibility of a drug effect by the anticoagulation. In total, the impact of anticoagulation on thrombus perviousness seems to be of relevance, as (i) the determination of stroke etiology based on imaging parameters gets challenging if prior OAC intake alters clot characteristics, (ii) neurointerventional procedure may be altered by anticipated thrombus composition regarding applied devices. Interestingly, endovascular reperfusion rates are shown to be similar between patients with and without anticoagulation (23), though a recent study suggested better success rate in patients treated with direct OAC (24). A larger analysis of thrombus characteristics comparing thrombi of patients with direct OAC to patients with vitamin-K-antagonist will be of interest to clarify, if this neurointerventional observation is based on a drug specific pathophysiologic effect.

Beneath the retrospective and monocentric study design, our study has further limitations. Main limitation is the small number of patients in the cohort and its subgroups that reduces the power of the analysis and limits the validity of the presented results despite reaching the significance level. Due to the fact, the results were remarkable despite the sample size, we considered the findings should be presented to give a new impact for discussions in the stroke community and for constructing larger trials. For that reason of small groups, it was not possible to consider detailed coagulation parameters for statistical analysis, which should be evaluated in future studies. Next, the histologic and imaging groups do not have the same clinical characteristics and subgroups as these are independent cohorts, which were gathered during different timeframes. However, in both cohorts, patients were consecutively assessed to avoid bias in the study. Further, the histologic analysis was restricted to an evaluation of the relative thrombus composition. Thrombus microstructure itself-which may be altered by anticoagulation-was not investigated. Given the fact that imaging perviousness was affected by anticoagulation, such analysis would be important for a further pathophysiologic understanding. In that context, a control group of OAC+ patients with non-cardioembolic stroke (with an anticoagulation for a non-cardioembolic reason) would be helpful for future studies. Further, as thrombi of patients with posterior circulation stroke differ from anterior circulation thrombi (25), the results cannot be generalized for the posterior circulation, but further studies are required in future. Last, we investigated thrombi of patients with a large vessel occlusion, but strokes despite anticoagulation may also appear as a minor stroke without large vessel occlusion. This patient group was not studied as thrombus characteristics cannot be assessed.

CONCLUSION

The present study indicates that ischemic strokes in patients with sufficient anticoagulation may not necessarily be caused by another so far undetected non-cardioembolic source. At the first sight, contradictory results of the histologic and imaging analyses might be explained by an effect of anticoagulation on the clot microstructure and not on the overall clot composition of cardioembolic thrombi. Anticoagulation seems to have an effect on thrombus perviousness, which may be of relevance for the diagnostic work-up concerning the choice of secondary prophylaxis and thrombectomy procedure in future. Given the small and exploratory approach of our study, larger studies on that topic must be performed. Though the thrombus analysis alone will not be sufficient to explain the stroke etiology alone, it may help to better understand pathophysiology of stroke despite anticoagulation and improve secondary prophylaxis to prevent stroke recurrence.

REFERENCES

- Spence JD. Cardioembolic stroke: everything has changed. Stroke Vasc Neurol. (2018) 3:76–83. doi: 10.1136/svn-2018-000143
- Kleindorfer DO, Towfighi A, Chaturvedi S, Cockroft KM, Gutierrez J, Lombardi-Hill D, et al. 2021 guideline for the prevention of stroke in patients with stroke and transient ischemic attack: a guideline from the american heart Association/American Stroke Association. *Stroke*. (2021) 52:e364–e467. doi: 10.1161/STR.00000000000375
- 3. January CT, Wann LS, Calkins H, Chen LY, Cigarroa JE, Cleveland JC Jr, et al. 2019 AHA/ACC/HRS focused update of the 2014. AHA/ACC/HRS guideline for the management of patients with atrial fibrillation: a report of the American College of Cardiology/American Heart Association Task Force on Clinical Practice Guidelines and the Heart Rhythm Society in Collaboration With the Society of Thoracic Surgeons. *Circulation*. (2019) 140:e125-e51. doi: 10.1161/CIR.00000000000665
- Seiffge DJ, De Marchis GM, Koga M, Paciaroni M, Wilson D, Cappellari M, et al. Ischemic stroke despite oral anticoagulant therapy in patients with atrial fibrillation. *Ann Neurol.* (2020) 87:677–87. doi: 10.1002/ ana.25700
- Yaghi S, Henninger N, Giles JA, Leon Guerrero C, Mistry E, Liberman AL, et al. Ischaemic stroke on anticoagulation therapy and early recurrence in acute cardioembolic stroke: the IAC study. *J Neurol Neurosurg Psychiatry*. (2021) 92:1062–7. doi: 10.1136/jnnp-2021-326166
- International Warfarin Pharmacogenetics C, Klein TE, Altman RB, Eriksson N, Gage BF, Kimmel SE, et al. Estimation of the warfarin dose with clinical and pharmacogenetic data. N Engl J Med. (2009) 360:753– 64. doi: 10.1056/NEJMoa0809329
- Freedman B, Martinez C, Katholing A, Rietbrock S. Residual risk of stroke and death in anticoagulant-treated patients with atrial fibrillation. *JAMA Cardiol.* (2016) 1:366–8. doi: 10.1001/jamacardio.2016.0393
- Heo JH, Nam HS, Kim YD, Choi JK, Kim BM, Kim DJ, et al. Pathophysiologic and therapeutic perspectives based on thrombus histology in stroke. *J Stroke*. (2020) 22:64–75. doi: 10.5853/jos.2019.03440
- Staessens S, Francois O, Brinjikji W, Doyle KM, Vanacker P, Andersson T, et al. Studying stroke thrombus composition after thrombectomy: what can we learn? *Stroke*. (2021) 52:3718–27. doi: 10.1161/STROKEAHA.121.034289

DATA AVAILABILITY STATEMENT

The raw data supporting the conclusions of this article will be made available by the authors, without undue reservation.

ETHICS STATEMENT

The studies involving human participants were reviewed and approved by Ethikkomission, Klinikum rechts der Isar der TU München. Written informed consent for participation was not required for this study in accordance with the national legislation and the institutional requirements.

AUTHOR CONTRIBUTIONS

BI and MB contributed to the study concept and design. BI, TBB, CM, JH, MHP, CZ, SW, and MB participated in the data acquisition and analysis. BI, MB, and TBB wrote the manuscript with contributions from all authors.

- Patel TR, Fricano S, Waqas M, Tso M, Dmytriw AA, Mokin M, et al. Increased perviousness on CT for acute ischemic stroke is associated with fibrin/plateletrich clots. *AJNR Am J Neuroradiol*. (2021) 42:57–64. doi: 10.3174/ajnr.A6866
- Berndt M, Friedrich B, Maegerlein C, Moench S, Hedderich D, Lehm M, et al. Thrombus permeability in admission computed tomographic imaging indicates stroke pathogenesis based on thrombus histology. *Stroke.* (2018) 49:2674–82. doi: 10.1161/STROKEAHA.118.021873
- Kufner A, Erdur H, Endres M, Nolte CH, Scheel M, Schlemm L. Association between thrombus perviousness assessed on computed tomography and stroke cause. *Stroke.* (2020) 51:3613– 22. doi: 10.1161/STROKEAHA.120.031148
- Boeckh-Behrens T, Kleine JF, Zimmer C, Neff F, Scheipl F, Pelisek J, et al. Thrombus histology suggests cardioembolic cause in cryptogenic stroke. *Stroke.* (2016) 47:1864–71. doi: 10.1161/STROKEAHA.116.0 13105
- Adams HP Jr, Bendixen BH, Kappelle LJ, Biller J, Love BB, et al. Classification of subtype of acute ischemic stroke. Definitions for use in a multicenter clinical trial. TOAST. Trial of org 10172 in acute stroke treatment. *Stroke.* (1993) 24:35–41. doi: 10.1161/01.STR.24.1.35
- Zaidat OO, Yoo AJ, Khatri P, Tomsick TA, von Kummer R, Saver JL, et al. Recommendations on angiographic revascularization grading standards for acute ischemic stroke: a consensus statement. *Stroke.* (2013) 44:2650– 63. doi: 10.1161/STROKEAHA.113.001972
- Boeckh-Behrens T, Schubert M, Forschler A, Prothmann S, Kreiser K, Zimmer C, et al. The impact of histological clot composition in embolic stroke. *Clin Neuroradiol.* (2016) 26:189–97. doi: 10.1007/s00062-014-0347-x
- Berndt M, Prothmann S, Maegerlein C, Oberdieck P, Zimmer C, Hegge B, et al. Artificial stroke clots: how wide is the gap to the real world? *World Neurosurg*. (2018) 110:e90–e9. doi: 10.1016/j.wneu.2017.10.090
- Essig F, Kollikowski AM, Pham M, Solymosi L, Stoll G, Haeusler KG, et al. Immunohistological analysis of neutrophils and neutrophil extracellular traps in human thrombemboli causing acute ischemic stroke. *Int J Mol Sci.* (2020) 21:7387. doi: 10.3390/ijms21197387
- Drabik L, Wolkow P, Undas A. Fibrin clot permeability as a predictor of stroke and bleeding in anticoagulated patients with atrial fibrillation. *Stroke.* (2017) 48:2716–22. doi: 10.1161/STROKEAHA.117.0 18143

- Gauer JS, Riva N, Page EM, Philippou H, Makris M, Gatt A, et al. Effect of anticoagulants on fibrin clot structure: a comparison between vitamin K antagonists and factor Xa inhibitors. *Res Pract Thromb Haemost.* (2020) 4:1269–81. doi: 10.1002/rth2.12443
- Zabczyk M, Majewski J, Karkowski G, Malinowski KP, Undas A. Vitamin K antagonists favourably modulate fibrin clot properties in patients with atrial fibrillation as early as after 3days of treatment: relation to coagulation factors and thrombin generation. *Thromb Res.* (2015) 136:832– 8. doi: 10.1016/j.thromres.2015.08.007
- Janion-Sadowska A, Chrapek M, Konieczynska M, Undas A. Altered fibrin clot properties predict stroke and bleedings in patients with atrial fibrillation on rivaroxaban. *Stroke.* (2018) 2018:STROKEAHA118023712. doi: 10.1161/STROKEAHA.118.0 23712
- Kupper C, Feil K, Wollenweber FA, Tiedt S, Herzberg M, Dorn F, et al. Endovascular stroke treatment in orally anticoagulated patients: an analysis from the German Stroke Registry-Endovascular Treatment. J Neurol. (2021) 268:1762–9. doi: 10.1007/s00415-020-1 0369-6
- Meinel TR, Kniepert JU, Seiffge DJ, Gralla J, Jung S, Auer E, et al. Endovascular stroke treatment and risk of intracranial hemorrhage in anticoagulated patients. *Stroke.* (2020) 51:892–8. doi: 10.1161/STROKEAHA.119.0 26606

 Berndt M, Poppert H, Steiger K, Pelisek J, Oberdieck P, Maegerlein C, et al. Thrombus histology of basilar artery occlusions : are there differences to the anterior circulation? *Clin Neuroradiol.* (2020) 31:753– 61. doi: 10.1007/s00062-020-00964-5

Conflict of Interest: The authors declare that the research was conducted in the absence of any commercial or financial relationships that could be construed as a potential conflict of interest.

Publisher's Note: All claims expressed in this article are solely those of the authors and do not necessarily represent those of their affiliated organizations, or those of the publisher, the editors and the reviewers. Any product that may be evaluated in this article, or claim that may be made by its manufacturer, is not guaranteed or endorsed by the publisher.

Copyright © 2022 Ikenberg, Boeckh-Behrens, Maegerlein, Härtl, Hernandez Petzsche, Zimmer, Wunderlich and Berndt. This is an open-access article distributed under the terms of the Creative Commons Attribution License (CC BY). The use, distribution or reproduction in other forums is permitted, provided the original author(s) and the copyright owner(s) are credited and that the original publication in this journal is cited, in accordance with accepted academic practice. No use, distribution or reproduction is permitted which does not comply with these terms.